# Rituximab for acute plasma-refractory thrombotic thrombocytopenic purpura

#### A case report and concise review of the literature

Axel Rüfer<sup>a</sup>, Doreen Brodmann<sup>a</sup>, Michael Gregor<sup>a</sup>, Johanna A. Kremer Hovinga<sup>b</sup>, Bernhard Lämmle<sup>b</sup>, Walter A. Wuillemin<sup>a</sup>

- <sup>a</sup> Division of Haematology, Department of Medicine, Kantonsspital Luzern, Luzern, Switzerland
- <sup>b</sup> Department of Haematology, University of Bern, Inselspital, Bern, Switzerland

## **Summary**

Thrombotic thrombocytopenic purpura (TTP) is a rare disease which responds well to plasma exchange treatment in the majority of patients. We report on a patient with acute TTP caused by severe autoantibody-mediated ADAMTS-13 deficiency, in whom remission was not achieved by initial treatment consisting of plasma exchange (PE), plasma infusion and corticosteroids, followed by vincristine and splenectomy. In view of the ongoing activity of TTP, treatment was initiated with rituximab, a chimaeric monoclonal antibody directed against the CD 20 antigen present on B lymphocytes. The patient received 4 weekly infusions of 375 mg/m<sup>2</sup>, each administered after the daily PE session and withholding PE until 48 hours later. Three weeks after the last infusion of rituximab a complete clinical and laboratory remission of this first episode of acute refractory TTP was documented. A concise review of the literature on the role of rituximab in patients with a first episode of acute plasma-refractory TTP suggests that rituximab in that situation may produce clinical remission in a significant proportion of patients, result in a lowered plasma requirement and avoid the complications of salvage immunosuppressive therapy. The use of rituximab in acute refractory TTP appears to be safe, with no excess infectious complications. We conclude that rituximab should be considered in TTP patients with acquired ADAMTS-13 deficiency who fail to respond clinically after 7–14 days of standard treatment with daily PE and glucocorticoids.

Key words: acute refractory thrombotic thrombocytopenic purpura; TTP; ADAMTS-13; rituximab

## Introduction

In 1924 Moschcowitz described the case of a sixteen-year-old girl who developed haemolytic anaemia, thrombocytopenia, neurological dysfunction and renal compromise. Death ensued from cerebral infarction and cardiac failure. Autopsy revealed widespread thromboses, particularly in the terminal arterioles [1], and later the name thrombotic thrombocytopenic purpura (TTP) was used to describe a clinical syndrome comprising five cardinal features – microangiopathic haemolytic anaemia, thrombocytopenia, fever, renal impairment and neurological dysfunction [2, 3].

Idiopathic acquired thrombotic thrombocytopenic purpura is a rare disease with a reported annual incidence of 4.5 per million [4]. Daily plasma exchange (PE) and replacement with fresh frozen plasma (FFP) has become the first-line therapy for TTP on the strength of clinical studies documenting a significant reduction in mortality from more than 90% to some 10%–20% [5]. The effectiveness of PE is generally attributed to the removal of circulating anti-ADAMTS-13 auto-antibodies and the concomitant supplementation of ADAMTS-13 activity [6, 7]. However, PE may also be effective in patients without severely deficient ADAMTS-13 activity [8].

About 10% to 20% of TTP patients show an incomplete response to daily PE or are refractory. Generally, escalation of therapy should be considered after at least 7–14 days of adequate treatment with PE or if the clinical course deteriorates during that time. In these cases, plasma treatment should be intensified first. If response fails to materialise, additional immunosuppressive treatment is indicated.

Besides corticosteroids, various other immunosuppressive or immune-modulating agents

The authors declare that they have no potential conflicts of interest.

have been given to patients with refractory or relapsing TTP. Case reports and small, uncontrolled series suggest that adding vincristine to the standard treatment may induce remission in refractory cases. Cyclophosphamide, cyclosporine, azathioprine and intravenous immunoglobulins have all been used successfully in small numbers of patients, but there are no clinical trials to guide the use of these immunosuppressive agents in the setting of acute refractory or chronic relapsing TTP [9–11].

For many years, splenectomy was performed empirically in patients with refractory or relapsing TTP, with reported remission rates in small case series of 50–100%. Relapses occur in a considerable proportion of patients and are significantly more frequent in patients with severe ADAMTS-13 deficiency [8, 12]. Resumption of plasma therapy is the treatment of first choice. Before the introduction of plasma therapy for TTP an improved survival rate was observed in splenectomised patients. Recently it was shown

that splenectomy in refractory and in relapsing TTP associated with anti-ADAMTS-13 autoanti-bodies induced disappearance of the antibodies, normalisation of ADAMTS-13 activity and clinical remission [13]. Further, splenectomy reduced the frequency of relapses in a large cohort of patients [14].

Treatment with rituximab, a chimaeric monoclonal antibody directed against the CD 20 antigen present on B lymphocytes, leads to clearance of B lymphocytes responsible for antibody production by complement-dependent cytotoxicity, antibody-dependent cellular cytotoxicity or directly by inducing apoptosis. Rituximab has been used successfully to treat lymphoproliferative B-cell malignancies and several immune mediated diseases [15].

We describe a patient presenting with a first episode of acute refractory TTP who was successfully treated with rituximab. We also review the literature on the role of rituximab in a first episode of acute refractory idiopathic TTP.

# Case report and clinical course

A 63-year-old female patient was admitted with a 3day history of recurrent episodes of dysphagia, dysarthria and facial palsy, dyspnoea and generalised weakness. Haemoglobin was 64 g/L (normal range 115-148 g/L) and platelet count  $9 \times 10^9/L$  (130–330  $\times$  10 $^9/L$ ). The peripheral blood smear revealed fragmented red cells with polychromasia. Levels of LDH (2237 U/L, normal range 240-480 U/L) and bilirubin (168 µmol/L, normal range <17 µmol/L) were elevated and serum haptoglobin was undetectable, reflecting a considerable degree of intravascular haemolysis. Direct Coombs' test was negative. There was laboratory evidence of myocardial ischaemia and tachyarrhythmia on the ECG, and echocardiography revealed a dilatative cardiomyopathy with an ejection fraction of 15%. Marked hyperthyroidism was noted with TSH <0.01 mU/L (0.27-4.2 mU/L) and free T4 >100 pmol/L (10-23 pmol/L) in the presence of anti-TSH receptor antibodies and anti-thyroid peroxidase antibodies.

Two years earlier the patient had been treated for stage IV B peripheral T-cell lymphoma. Treatment consisted of high-dose chemotherapy and autologous stem cell transplantation. Present staging evaluation showed a sustained complete remission.

The clinical diagnosis of acute acquired TTP was confirmed by the finding of severely deficient ADAMTS-13 activity (<3% of the normal) in the presence of circulating anti-ADAMTS-13 inhibitory antibodies (Figure 1). Measurement of ADAMTS-13 activity and of inhibitory antibodies was performed as previously described [6, 16]. Therapy with PE and plasma infusion (PI) was promptly instituted and glucocorticoids were added (1 mg prednisone per kg bodyweight daily).

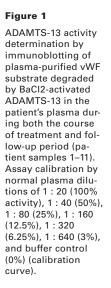

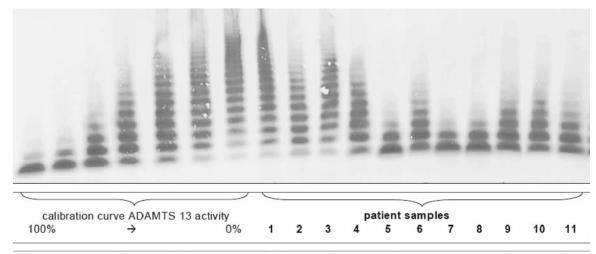

patient ADAMTS 13 activity 1 week 0, <3% 2 week 1, 8% 3 week 3, <5% 4 week 5, 12.5%

5 week 7, 40%

6 week 8, 20%
7 week 12, 75%
8 week 16, 50%
9 week 18, 20%
10 week 29, 17.5%
11 week 34, 30%

Figure 2

Platelet count during both the course of treatment and followup period. Treatment with daily PE, PI and alucocorticoids was started at diagnosis without achieving remission of TTP within 10 days. In spite of escalation of therapy with vincristine (days 11, 21, 37) and splenectomy (week 5) the platelet count was continuously well below 150 g/L Rituximab was administered at week 10, 11, 12, 13. At week 16 treatment with PE and PI was stopped with a platelet count of 142 g/L at that time. The platelet count remained above 150 g/L during the later follow-up period.

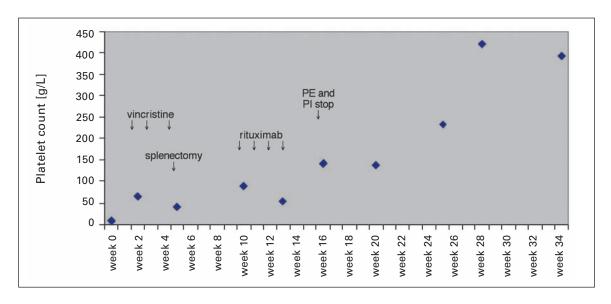

Despite treatment with daily PE, PI and glucocorticoids and transiently increasing ADAMTS-13 activity, TTP activity was ongoing 10 days after initiation of therapy, with haemoglobin of 90 g/L, platelet count 64  $\times$  10%/L and recurrent severe ADAMTS-13 deficiency (<5%). Treatment was therefore supplemented by vincristine infusions (2 mg intravenously on each occasion) on days 11, 21 and 37. However, remission was not achieved by that day (haemoglobin 74 g/L and platelet count 59  $\times$  10%/L). Splenectomy was therefore performed next day. Four weeks later haemoglobin was 93 g/L, platelet count 89  $\times$  10%/L and hence TTP activity was still present despite daily PE and PI in combination with glucocorticoids.

The documented autoimmune aetiology of TTP in this patient provided the rationale for the use of the monoclonal antibody rituximab. This was given as 4 weekly infusions (week 10, 11, 12, 13) at a dose of 375 mg/m², each administered after the daily PE session and withholding PE until 48 hours later. Three weeks after the last infusion of rituximab, 16 weeks after initial presentation, PE and PI could be withdrawn. At that time haemoglobin was 104 g/L, platelet count 142 × 10°/L and ADAMTS-13 activity 20%. Haemoglobin and platelet count rose steadily until the last follow-up visit at week 34, with values of 138 g/L and 394 × 10°/L respectively

(Figure 2), when complete clinical and laboratory remission of TTP was documented.

TSH and free T4 values returned to normal within two weeks after initiation of therapy with PE, PI and glucocorticoids, and remained within normal limits without treatment at the last follow-up visit at week 34.

Treatment of TTP was complicated by a left-sided subphrenic abscess post-splenectomy, necessitating drainage, and a left-sided pleural empyema, for which a thoracotomy with debridement had to be performed at week 21. Furthermore, the patient developed pulmonary embolism at week 26 and had to be orally anticoagulated with a target INR of 2.0–3.0.

Two weeks after the last follow-up visit, 23 weeks after the last administration of rituximab, the patient died suddenly at home and unfortunately a post-mortem examination was not agreed on. In view of the dilatative cardiomyopathy with a severely reduced ejection fraction on admission, which was attributed to the prior high dose chemotherapy and autologous stem cell transplantation but could have also been due to the TTP itself, and which had caused multiple episodes of ventricular tachycardia during plasma exchange therapy with persistent impairment of the ejection fraction even after remission of TTP, sudden cardiac death is the most likely explanation.

### Review of the literature

The role of rituximab in relapsing TTP has recently been reviewed [17]. Our review focused on cases with a first episode of acute refractory idiopathic TTP. We carried out a concise review of the literature covering publications between the first case report in 2002 up to April 2007. We searched in the PubMed database of the U.S. National Library of Medicine for "acute refractory". "thrombotic thrombocytopenic purpura", "TTP" and "rituximab". While reviewing these articles we focused on case reports and case series reporting on rituximab in the treatment of a first episode of acute refractory idiopathic TTP. We defined refractoriness of TTP as failure of standard treatment with PE and addition of other therapeutic modalities such as immunosuppressive agents

and/or splenectomy to induce remission. Eight case reports or case series were identified which fulfilled these criteria [18–25]. The results of the published studies are summarised in Table 1.

Chemnitz et al. [18] reported on two patients with a first episode of acute refractory TTP. The first was a 39-year-old female patient in whom ADAMTS-13 activity before treatment was <1% in the presence of inhibitory antibodies against ADAMTS-13. Treatment consisted of PE and glucocorticoids. In view of clinical deterioration, treatment with vincristine was added. After 12 days of treatment with no significant response, rituximab was started and repeated weekly. After 4 courses of rituximab the patient's condition improved gradually and laboratory values nor-

malised completely, with ADAMTS-13 activity of 100% without a detectable inhibitor.

The second was a 37-year-old female patient who received vincristine after unsuccessful treatment with PE and glucocorticoids. After 11 days it was decided to treat the patient with rituximab. She received two cycles, after which a response was noted, and was discharged on day 45. The laboratory values completely normalised after 77 days. The patient remained in complete remission for almost one year after treatment.

Sallah et al. [19] published five cases with refractory TTP, at least one patient fulfilling the criteria of a first episode of acute refractory TTP. The treatment of this 32-year-old patient prior to administration of rituximab consisted of prednisone, PE, vincristine and splenectomy. After 3½ months of treatment and ongoing TTP, rituximab was given and resulted in complete remission of TTP with normalisation of ADAMTS-13 activity and a response lasting for 13 months.

Koulova et al. [20] reported on a 40-year-old male who was initially treated with glucocorticoids concurrently with PE. After 5 consecutive plasma exchanges with persistent low platelet count, therapy with vincristine was initiated. After 14 days of unsuccessful treatment rituximab was started, although the platelet count began to rise even before the initiation of rituximab. Because of proteinuria on admission a renal biopsy was obtained and a chronic membranous "lupus-like" glomerulonephropathy was diagnosed with a stable clinical course.

Millward et al. [21] reported the case of a 20year-old female who was treated with prednisone and daily PE. After 17 daily PE sessions, which had been complicated by an anaphylactic reaction and renal failure necessitating haemodialysis, the platelet count gradually declined again. At that point rituximab was administered. Approximately six hours after the rituximab infusion the patient developed acute respiratory failure and cardiogenic shock and was transferred to the intensive care unit, where the clinical condition was stabilised. After four additional plasma exchanges the platelet count increased and LDH declined to normal values. The patient was discharged four weeks after initial presentation.

The case report by Scott et al. [22] describes a 21-year-old woman treated by daily PE. On days 12, 18, and 29 after diagnosis PE was discontinued, and on each occasion a rapid drop in platelet count and elevation of LDH occurred. She was therefore treated by intravenous prednisolone on days 32, 33 and 34 after diagnosis, and was given rituximab on days 39, 47, 54 and 60. Daily plasma exchange was discontinued on day 49. There was no evidence of relapse 150 days after diagnosis.

Fakhouri et al. [23] reported two patients with absent remission of TTP after at least 3 weeks of PE, who therefore received 4 weekly infusions of rituximab. In both patients PE was discontinued before treatment with rituximab and was not resumed afterwards. PI was continued for at least 3 weeks and progressively tapered after the induction of clinical remission, which was defined by both the regression of visceral ischaemic signs if initially present and normalisation of standard blood parameters (platelet count >150×109/L and haemoglobin level >120 g/l). Both pa-

 Table 1

 Results of published studies on rituximab in patients with a first episode of acute refractory TTP.

Number of patients treated (n)	Age	Sex M, F	ADAMTS-13 activity <5% (n)	Therapy before rituximab application	Therapy during rituximab application	Time from diagnosis to rituximab therapy	Rituximab doses, cycles (n)	Clinical remission (n)	Serious rituximab related side effects	Follow-up months (median: 5)
2	37–39	0, 2	1 *	PE, Steroids, V	PE, Steroids, V	11–12 days	375 mg/m², 2–4	2	none	2 to 12
1	32	NR	1	PE, Steroids, V, SPE	NR	3½ months	375 mg/m², 4	1	none	13
1	40	1, 0	NR	PE, V	NR	14 days	375 mg/m², 4	1	none	5
1	20	0, 1	NR	PE, Steroids	PE	18 days	375 mg/m², 1	1	acute respiratory failure, cardiogenic shock	NR
1	21	0, 1	1	PE, Steroids	PE	39 days	340 mg/m², 4	1	NR	5
2	21–58	0, 2	2	PE, Steroids, V	PI, Steroids	at least 21 days	375 mg/m², 4	2	none	9
2	39–62	0, 2	2	PE, Steroids, V	PE, Steroids, V	11–42 days	375 mg/m², 4	2	none	NR
14	23–65	4, 10	12 **	PE, Steroids	PE	at least 7 days	375 mg/m², 4–8	14	none	1 to 25
1	63	0, 1	1	PE, PI, Steroids, V, SPE	PE, PI, Steroids	67 days	375 mg/m², 4	1	none	4
	patients treated (n)  2  1  1  1  2  2	patients treated (n)  2	patients treated (n)         M, F           2         37-39         0, 2           1         32         NR           1         40         1, 0           1         20         0, 1           2         21-58         0, 2           2         39-62         0, 2           14         23-65         4, 10	patients treated (n)         M, F         activity            2         37–39         0, 2         1 *           1         32         NR         1           1         40         1, 0         NR           1         20         0, 1         NR           1         21         0, 1         1           2         21–58         0, 2         2           2         39–62         0, 2         2           14         23–65         4, 10         12 **	patients treated (n)         M, F         activity <5% (n)         rituximab application           2         37–39         0, 2         1 *         PE, Steroids, V           1         32         NR         1         PE, Steroids, V, SPE           1         40         1, 0         NR         PE, V           1         20         0, 1         NR         PE, Steroids           1         21         0, 1         1         PE, Steroids           2         21–58         0, 2         2         PE, Steroids, V           2         39–62         0, 2         2         PE, Steroids, V           14         23–65         4, 10         12 **         PE, Steroids           1         63         0, 1         1         PE, PI, Steroids, V	patients treated (n)         M, F         activity <5% (n)         rituximab application         rituximab application           2         37–39         0, 2         1 *         PE, Steroids, V         PE, Steroids, V           1         32         NR         1         PE, Steroids, V, SPE         NR           1         40         1, 0         NR         PE, V         NR           1         20         0, 1         NR         PE, Steroids         PE           2         21–58         0, 2         2         PE, Steroids, V         PI, Steroids           2         39–62         0, 2         2         PE, Steroids, V         PE, Steroids, V           14         23–65         4, 10         12 **         PE, Steroids, V         PE, PI, Steroids, V           1         63         0, 1         1         PE, PI, Steroids, V         PE, PI, Steroids	patients treated (n)         M, F         activity <5% (n)         rituximab application         rituximab application         diagnosis to rituximab therapy           2         37–39         0, 2         1 *         PE, Steroids, V         PE, Steroids, V         11–12 days           1         32         NR         1         PE, Steroids, V, SPE         NR         3½ months           1         40         1, 0         NR         PE, V         NR         14 days           1         20         0, 1         NR         PE, Steroids         PE         18 days           1         21         0, 1         1         PE, Steroids, V         PI, Steroids         at least 21 days           2         39–62         0, 2         2         PE, Steroids, V         PE, Steroids, V         11–42 days           14         23–65         4, 10         12 **         PE, Steroids, V         PE, PI, Steroids         67 days	patients treated (n)         M, F         activity <5% (n)         rituximab application         rituximab application         rituximab application         diagnosis to rituximab therapy cycles (n)           2         37–39         0, 2         1 *         PE, Steroids, V         PE, Steroids, V         11–12 days         375 mg/m², 2-4           1         32         NR         1         PE, Steroids, V, SPE         NR         3½ months         375 mg/m², 4           1         40         1, 0         NR         PE, V         NR         14 days         375 mg/m², 4           1         20         0, 1         NR         PE, Steroids         PE         18 days         375 mg/m², 4           2         21–58         0, 2         2         PE, Steroids, V         PI, Steroids         at least 21 days         375 mg/m², 4           2         39–62         0, 2         2         PE, Steroids, V         PE, Steroids, V         11–42 days         375 mg/m², 4           14         23–65         4, 10         12 **         PE, Steroids, V         PE, PI, Steroids, V         11–42 days         375 mg/m², 4-8           1         63         0, 1         1         PE, PI, Steroids, V         PE, PI, Steroids, V         PE, PI, Steroids         67	patients treated (n)         M, F         activity <5% (n)         rituximab application         rituximab application         diagnosis to rituximab therapy cycles (n)         doses, cycles (n)         remission (n)           2         37–39         0, 2         1 *         PE, Steroids, V         PE, Steroids, V         11–12 days         375 mg/m², 2-4         2           1         32         NR         1         PE, Steroids, V, SPE         NR         3½ months         375 mg/m², 4         1           1         40         1, 0         NR         PE, V         NR         14 days         375 mg/m², 4         1           1         20         0, 1         NR         PE, Steroids         PE         18 days         375 mg/m², 4         1           2         21–58         0, 2         2         PE, Steroids, V         PE, Steroids         at least 21 days         375 mg/m², 4         2           2         39–62         0, 2         2         PE, Steroids, V         PE, Steroids, V         11–42 days         375 mg/m², 4         2           14         23–65         4, 10         12 **         PE, Steroids, V         PE, PI, Steroids         67 days         375 mg/m², 4         14           1         63 <td< td=""><td>patients treated (n)         M, F         activity  &lt;5% (n)         rituximab application         rituximab application         diagnosis to rituximab therapy         doses, cycles (n)         remission (n)         related side effects           2         37-39         0, 2         1*         PE, Steroids, V         PE, Steroids, V         11-12 days         375 mg/m², 2-4         2         none           1         32         NR         1         PE, Steroids, V, SPE         NR         3½ months         375 mg/m², 4         1         none           1         40         1, 0         NR         PE, V         NR         14 days         375 mg/m², 4         1         none           1         20         0, 1         NR         PE, Steroids         PE         18 days         375 mg/m², 375 mg/m², 1         1         acute respiratory failure, cardiogenic shock           1         21         0, 1         1         PE, Steroids, V         PE         39 days         340 mg/m², 375 mg/m², 2         1         NR           2         21-58         0, 2         2         PE, Steroids, V         PI, Steroids, V         11-42 days         375 mg/m², 375 mg/m², 2         2         none           14         23-65         4, 10         12 **</td></td<>	patients treated (n)         M, F         activity <5% (n)         rituximab application         rituximab application         diagnosis to rituximab therapy         doses, cycles (n)         remission (n)         related side effects           2         37-39         0, 2         1*         PE, Steroids, V         PE, Steroids, V         11-12 days         375 mg/m², 2-4         2         none           1         32         NR         1         PE, Steroids, V, SPE         NR         3½ months         375 mg/m², 4         1         none           1         40         1, 0         NR         PE, V         NR         14 days         375 mg/m², 4         1         none           1         20         0, 1         NR         PE, Steroids         PE         18 days         375 mg/m², 375 mg/m², 1         1         acute respiratory failure, cardiogenic shock           1         21         0, 1         1         PE, Steroids, V         PE         39 days         340 mg/m², 375 mg/m², 2         1         NR           2         21-58         0, 2         2         PE, Steroids, V         PI, Steroids, V         11-42 days         375 mg/m², 375 mg/m², 2         2         none           14         23-65         4, 10         12 **

<sup>\*</sup> one case not reported

<sup>\*\*</sup> one case ADAMTS-13 activity 12%, one case ADAMTS-13 activity 64%

PE = plasma exchange, PI = plasma infusion, SPE = splenectomy, V = vincristine, NR = not reported

tients achieved remission of TTP with an increase in ADAMTS-13 activity and disappearance of inhibitory antibodies from plasma.

The report by Darabi et al. [24] describes another two cases. The first is that of a 39-year-old woman, who despite treatment with daily PE and methylprednisolone presented worsening signs of haemolysis and deterioration of clinical symptoms. She therefore received vincristine on days 7, 12 and 16 and methylprednisolone daily. Her clinical condition continued to worsen despite intensification of PE. On day 11, the first of 4 doses of rituximab was administered after PE. The clinical situation improved dramatically after day 15 and next day improvement of ADAMTS-13 activity and disappearance of the inhibitor was noted. The patient was discharged on day 28 with ADAMTS-13 activity of 48%. After one day at home she was readmitted as her platelet count had falled just below 100×10<sup>9</sup>/L. After another two weeks of PE and all 4 doses of rituximab she was discharged with a platelet count above 150× 109/L.

The second case was a 62-year-old woman with a history of systemic lupus erythematosus. Daily PE treatment was initiated and platelets increased to normal values after 7 days. After another three days PE treatment was omitted but had to be resumed and intensified by adding prednisone, as the clinical status and laboratory values failed to respond. After 42 days rituximab was given and again administered on days 48, 53 and 63. Both prednisone and PE were tapered and stopped eventually with complete recovery of platelet counts.

The largest case series involving a first episode of acute refractory TTP was published by Scully et al. [25]. Acute refractory TTP was defined as failure to achieve either a normal platelet count following 7 days of PE, or deterioration in clinical symptoms despite standard therapy during the first episode of TTP. Remission was defined as sustained normal platelet count, absence of clinical manifestations of TTP and cessation of PE. On admission all patients received i.v. methylprednisolone daily for three days. In total, 14 cases have been reported which fulfilled the criteria of acute refractory TTP, 12 cases had ADAMTS-13 activity <5%, one case had 12% enzyme activity and one case had no measured baseline ADAMTS-13 activity but had normal ADAMTS-13 activity following 6 weeks' treatment elsewhere with PE and prednisolone. Thirteen patients had evidence of an inhibitor to ADAMTS-13 and/or IgG antibodies ADAMTS-13 on admission. All patients received a weekly i.v. rituximab infusion for four weeks immediately following PE. The median ADAMTS-13 activity following 4 weekly rituximab treatments was 90% (range: 29-109%). There was a significant decrease in IgG antibody titre with no evidence of an inhibitor in any patient following treatment with rituximab and at 3 months' follow-up. Treatment with rituximab was associated with rapid normalisation of clinical features and laboratory parameters within a median of 11 days after initiation of therapy. No relapse of TTP was recorded after treatment with rituximab, and treatment was well tolerated.

## Discussion

The mainstay of treatment of acute acquired TTP is daily PE and replacement with FFP. The effectiveness of this treatment approach has been clearly established and has recently been reviewed [26]. PE should be instituted soon after presentation, since delay in initiating treatment may increase treatment failure and mortality [27]. It is empirically recommended that daily PE should continue for a minimum of two days after achievement of remission, defined as a normal platelet count and LDH value, rising haemoglobin and a normal neurological status [28]. Measuring ADAMTS-13 activity and anti-ADAMTS-13 inhibitory antibody levels in addition to the clinical categories idiopathic TTP and non-idiopathic TTP are predictive of the outcome and may be useful in tailoring treatment [29].

Despite the considerable improvement in survival with the early institution of daily PE in patients with TTP, there is a subset of patients with either an incomplete, delayed or absent response to this standard treatment. Although there is no

generally accepted definition of refractory disease, escalation of therapy should be considered after 7–14 days of adequate treatment with daily PE and corticosteroids if the clinical course deteriorates during that time. In such cases, intensification of PE or the addition of immunosuppressive drugs such as vincristine, cyclophosphamide or cyclosporine has been recommended.

There is increasing evidence that the use of rituximab, a chimaeric monoclonal antibody against the CD20 antigen depleting B cells in the circulation and lymphoid tissues, has a role in the treatment of acute refractory and relapsing autoimmune TTP due to ADAMTS-13 inhibitory antibodies. However, there is still a lack of reliable data on the optimal time schedule and dose, duration of therapy, possible risk stratification according to the level of inhibitory antibody-titre, long term maintenance of remission and side effects in patients with acute refractory and relapsing TTP.

Placing rituximab in that setting, it is necessary to balance the risks and benefits of different

treatment modes. PE is expensive and often associated with complications related to venous access lines including infection, catheter thrombosis, hypoxaemia, hypotension and transfusion reactions [30]. The use of vincristine may cause neuropathy. Splenectomy in acute TTP carries the risks associated with surgical procedures during an acute episode of TTP and the possibility of acute postoperative exacerbations of TTP. In our patient the left-sided subphrenic abscess and the leftsided pleural empyema, both needing surgical intervention, are most probably attributable to the splenectomy and might have been prevented by earlier introduction of rituximab treatment. The case report by Millward et al. [21] illustrates a potential life-threatening side effect of rituximab, although the patient was clearly at risk because of a prior anaphylactic reaction to PE and renal failure necessitating haemodialysis. On the other hand, with the above-mentioned exception rituximab was well tolerated and did not cause infectious complications despite low levels of B lymphocytes when measured. There is evidence from the largest case series published to date that treating acute refractory TTP patients with rituximab as early as 7 days after admission will induce a rapid and high rate of remission and is associated with very few short term side effects [25]. This will also lead to a reduction in plasma requirement and increase patient safety by diminishing potential side effects of the plasma exchange procedure. We therefore suggest using rituximab fairly early, within 7–14 days of admission, in patients with acute refractory TTP.

The optimal dose of rituximab in acute refractory and relapsing TTP has not been defined. In the majority of cases a dose of 375 mg/m² once weekly for four weeks is given, which is the accepted dose schedule for the treatment of lymphoproliferative B-cell malignancies. Reviewing the literature on cases with a first episode of acute refractory TTP, it may be noted that patients achieve remission even with a single dose or two weekly doses of rituximab [16, 19]. Whether a dose of 375 mg/m² once or twice or a reduction of the single administered dose would be sufficient in refractory or relapsing TTP patients needs further study.

In all published case reports addressing the first episode of acute refractory TTP the follow-up period was short, ranging from 1–25 months [18–25]. There is thus little information about the duration of the TTP remission and the rate of late relapses after treatment with rituximab in patients with acute refractory TTP. The majority of the reported cases achieved clinical remission and improved ADAMTS-13 activity. These encouraging results argue in favour of conducting multicentre, randomised controlled trials evaluating the optimal time schedule and dose, duration of therapy, possible risk stratification according to

the level of inhibitory antibody-titre, and long-term effects and side effects of rituximab in patients with a first episode of acute refractory TTP [31].

A literature review based on several case reports has of course its limitations. Firstly, there is strong potential for publication bias. Thus these case reports on successful treatment of acute refractory TTP with rituximab should be interpreted with caution as far as firm new clinical evidence is concerned. Secondly, there is no universally accepted definition of refractory disease or of disease remission. These terms have therefore not been uniformly used in different case reports and case series, and this renders comparison of study results difficult.

To our surprise, our patient had not only detectable circulating anti-ADAMTS-13 inhibitory antibodies but also anti-TSH receptor and antithyroid peroxidase antibodies with marked hyperthyroidism. With the administration of glucocorticoids and the initiation of daily PE, presumably removing the highly protein-bound T4 and T3 molecules as well as the anti-TSH receptor and anti-thyroid peroxidase antibodies, TSH and free T4 became normal within two weeks and remained within normal limits during the followup period. Hence the simultaneous occurrence of multiple autoantibodies causing such different diseases as TTP and hyperthyroidism further emphasises the association of autoimmune mediated TTP with other autoimmune disorders. To the best of our knowledge this is the first description of the concomitant occurrence of thyrotoxicosis and TTP.

In summary, rituximab has a role in the treatment of patients with a first episode of acute refractory autoantibody-induced TTP, as shown in this and previous cases. Induction of remission by rituximab is associated with the disappearance of ADAMTS-13 inhibitors and normalisation of ADAMTS-13 activity. Treatment with rituximab appears to be both effective and safe, possibly leading to a significant reduction in plasma requirement and complications of salvage immunosuppressive therapy. We conclude that, on the basis of the literature review, rituximab should be considered in TTP patients who fail to respond after 7–14 days of standard treatment with daily PE and glucocorticoids.

Correspondence:
Axel Rüfer, M.D.
Division of Haematology
Department of Medicine
Kantonsspital Luzern
CH-6000 Luzern 16
Switzerland
E-Mail: axel.ruefer@ksl.ch

#### References

- 1 Moschcowitz E. Hyaline thrombosis of the terminal arterioles and capillaries: A hitherto undescribed disease. Proc NY Pathol Soc. 1924;24:21–4.
- 2 George JN. Thrombotic Thrombocytopenic Purpura. N Engl J Med. 2006;354:1927–35.
- 3 Lämmle B, Kremer Hovinga JA, Alberio L. Thrombotic thrombocytopenic purpura. J Thromb Haemost. 2005;3:1663– 75.
- 4 Terrell DR, Williams LA, Vesely SK, Lämmle B, Kremer Hovinga JA, George JN. The incidence of thrombotic thrombocytopenic purpura-hemolytic syndrome: all patients, idiopathic patients, and patients with severe ADAMTS-13 deficiency. J Thromb Haemost. 2005;3:1432–6.
- 5 Rock GA, Shumak KH, Buskard NA, Blanchette VS, Kelton JG, Nair RC, et al. Comparison of plasma exchange with plasma infusion in the treatment of thrombotic thrombocytopenic purpura. Canadian Apheresis Study Group. N Engl J Med. 1991;325:393–7.
- 6 Furlan M, Robles R, Galbusera M, Remuzzi G, Kyrle PA, Brenner B, et al. Von Willebrand factor-cleaving protease in thrombotic thrombocytopenic purpura and the hemolytic-uremic syndrome. N Engl J Med. 1998;339:1578–84.
- 7 Tsai HM, Lian EC. Antibodies to von Willebrand factor-cleaving protease in acute thrombotic thrombocytopenic purpura. N Engl J Med. 1998;339:1585–94.
- 8 Vesely SK, George JN, Lämmle B, Studt JD, Alberio L, El-Harake MA, et al. ADAMTS13 activity in thrombotic throm-bocytopenic purpura-hemolytic uremic syndrome: relation to presenting features and clinical outcomes in a prospective co-hort of 142 patients. Blood. 2003;102:60–8.
- 9 Böhm M, Betz C, Miesbach W, Krause M. von Auer C, Geiger H, et al. The course of ADAMTS-13 activity and inhibitor titre in the treatment of thrombotic thrombocytopenic purpura with plasma exchange and vincristine. Br J Haematol. 2005; 129:644–52.
- 10 Ziman A, Mitri M, Klapper E, Pepkowitz SH, Goldfinger D. Combination vincristine and plasma exchange as initial therapy in patients with thrombotic thrombocytopenic purpura: one institution's experience and review of the literature. Transfusion, 2005;45:41–9.
- 11 Allford SL, Hunt BJ, Rose P, Machin S. Guidelines on the diagnosis and management of the thrombotic microangiopathic haemolytic anaemias. Br J Haematol. 2003;120:556–73.
- 12 Sadler JE, Moake JL, Miyata T, George JN. Recent advances in thrombotic thrombocytopenic purpura. Hematology 2004. Washington DC: American Society of Hematology. 2004:407– 23.
- 13 Kremer Hovinga JA, Studt JD, Demarmels Biasiutti F, Solenthaler M, Alberio L, Zwicky C, et al. Splenectomy in relapsing and plasma-refractory acquired thrombotic thrombocytopenic purpura. Haematologica. 2004;89:320–4.
- 14 Kappers-Klunne MC, Wijermans P, Fijnheer R, Croockewit AJ, van der Holt B, de Wolf JT, et al. Splenectomy for the treatment of thrombotic thrombocytopenic purpura. Br J Haematol. 2005;130:768–76.
- 15 Arnold DM, Dentali F, Crowther MA, Meyer RM, Cook RJ, Sigouin C, et al. Systematic review: efficacy and safety of rituximab for adults with idiopathic thrombocytopenic purpura. Ann Intern Med. 2007;146:25–33.
- 16 Studt JD, Böhm M, Budde U, Girma JP, Varadi K, Lämmle B. Measurement of von Willebrand factor-cleaving protease (ADAMTS-13) activity in plasma: a multicenter comparison of different assay methods. J Thromb Haemost. 2003;1:1882–7.
- 17 Yomtovian R, Niklinski W, Silver B, Sarode R, Tsai HM. Rituximab for chronic recurring thrombotic thrombocytopenic purpura: a case report and review of the literature. Br J Haematol. 2004;124:787–95.

- 18 Chemnitz J, Draube A, Scheid C, Schulz A, Diehl V, Sohngen D. Successful treatment of severe thrombotic thrombocytopenic purpura with the monoclonal antibody rituximab. Am J Hematol. 2002;71:105–8.
- 19 Sallah S, Husain A, Wan JY, Nguyen NP. Rituximab in patients with refractory thrombotic thrombocytopenic purpura. J Thromb Haemost. 2004;2:834–6.
- 20 Koulova L, Alexandrescu D, Dutcher JP, O'Boyle KP, Eapen S, Wiernik PH. Rituximab for the treatment of refractory idiopathic thrombocytopenic purpura (ITP) and thrombotic thrombocytopenic purpura (ITP): report of three cases. Am J Hematol. 2005;78:49–54.
- 21 Millward PM, Bandarenko N, Chang PP, Stagg KF, Afenyi-Annan A, Hay SN, Brecher ME. Cardiogenic shock complicates successful treatment of refractory thrombotic thrombocytopenia purpura with rituximab. Transfusion. 2005;45: 1481–6.
- 22 Scott SM, Szczepiorkowski ZM. Rituximab for TTP. Am J Hematol. 2005;80:87–8.
- 23 Fakhouri F, Vernant JP, Veyradier A, Wolf M, Kaplanski G, Binaut R, et al. Efficiency of curative and prophylactic treatment with rituximab in ADAMTS13-deficient thrombotic thrombocytopenic purpura: a study of 11 cases. Blood. 2005; 106:1932–7.
- 24 Darabi K, Berg AH. Rituximab can be combined with daily plasma exchange to achieve effective B-cell depletion and clinical improvement in acute autoimmune TTP. Am J Clin Pathol. 2006;125:592–97.
- 25 Scully M, Cohen H, Cavenagh J, Benjamin S, Starke R, Killick S, et al. Remission in acute refractory and relapsing thrombotic thrombocytopenic purpura following rituximab is associated with a reduction in IgG antibodies to ADAMTS-13. Br J Haematol. 2006;136:451–61.
- 26 Fontana S, Kremer Hovinga JA, Studt JD, Alberio L, Lämmle B, Mansouri Taleghani B. Plasma therapy in thrombotic thrombocytopenic purpura: Review of the literature and the Bern experience in a subgroup of patients with severe acquired ADAMTS-13 deficiency. Semin Hematol. 2004;41:48–59.
- 27 Pereira A, Mazzara R, Monteagudo J, Sanz C, Puig L, Martinez A, et al. Thrombotic thrombocytopenic purpura/haemolytic uremic syndrome: a multivariate analysis of factors predicting the response to plasma exchange. Ann Hematol. 1995;70:319–23.
- 28 Guidelines for the use of fresh-frozen plasma, cryoprecipitate and cryosupernatant. British Committee for Standards in Haematology, Blood Transfusion Task Force. Br J Haematol. 2004;126:11–28.
- 29 Zheng XL, Kaufman RM, Goodnough LT, Sadler JE. Effect of plasma exchange on plasma ADAMTS13 metalloprotease activity, inhibitor level, and clinical outcome in patients with idiopathic and nonidiopathic thrombotic thrombocytopenic purpura. Blood. 2004;103:4043–9.
- 30 Rizvi MA, Vesely SK, George JN, Chandler L, Duvall D, Smith JW, et al. Complications of plasma exchange in 71 consecutive patients treated for clinically suspected thrombotic thrombocytopenic purpura hemolytic-uremic syndrome. Transfusion. 2000:40:896–901.
- 31 George JN, Woodson RD, Kiss JE, Kojouri K, Vesely SK. Rituximab therapy for thrombotic thrombocytopenic purpura: a proposed study of the Transfusion Medicine/Haemostasis Clinical Trials Network with a systematic review of rituximab therapy for immune-mediated disorders. J Clin Apher. 2006; 21:49–56.