The laparoscopic approach in the median arcuate ligament syndrome

A case report

Emanuele Baldassarre^a, Giovanni Torino^b, Andrea Siani^b, Marco Barone^c, Gabriele Valenti^b

- ^a Department of Urology, Regional Hospital, Aosta, Italy
- ^b Department of Surgery, San Pietro Hospital Fatebenefratelli, Rome, Italy
- ^c Department of Anesthesiology, Regional Hospital, Aosta, Italy

Summary

A malposition of the median arcuate ligament (MAL) is a rare entity causing the celiac axis compression syndrome (CACS), first described by Harjola in 1963. The presence of anomalous fibrous diaphragmatic bands of the diaphragm compresses the celiac axis, especially during the expiration. In this report we present the fourth case in literature that was ever successfully treated by laparoscopy. A 38-year-old male presented with a history of intermittent epigastric pain, 15 kg weight loss caused by inappetence and frequent diarrhoea, over a 5-year period. The clinical examination revealed only a loud systolic bruit in the epigastrium, with loss of intensity during deep inspiration. Suspecting CACS, a spiral CT angiography

was requested. The CT demonstrated the MAL crossing anteriorly to the celiac artery (CA) and the sagittal and the tridimensional reconstructions demonstrated the CA narrowing due to compression, while the superior mesenteric artery (SMA) was normal. The MAL was laparoscopically divided, releasing the celiac axis. The surgical time was 130 minutes, without significant blood losses. At 3-months follow-up, the CT-scan demonstrated no evidence of CACS with complete recovery.

Key words: median arcuate ligament; celiac axis compression syndrome; malposition

Introduction

The celiac axis compression syndrome (CACS) is an infrequent entity caused by a low insertion of the diaphragmatic crus or by the malposition of the median arcuate ligament (MAL) [1].

Its incidence is unknown and its diagnosis involves different methods: angiography, angio-CT scan, gastric exercise tonometry and laparoscopic ultrasound scanning [2, 3].

The physiopathology of this syndrome is again unclear, however it seems related to the anomalous fibrous bands of the diaphragm that compress the celiac axis, especially during expiration [4].

Here we present an interesting case, laparoscopically treated with success.

Case report

A 38-year-old male marathon runner presented with a history of intermittent epigastric pain increased during running, 15 kg weight loss caused by inappetence and frequent diarrhoea, over a 5-year period. His medical history was negative for significant diseases or operations. The repeated endoscopies, laboratory examinations, ultrasonography and bowel series were negative. The clinical examination revealed only a loud systolic bruit in the epigastrium, with loss of intensity during deep inspiration. Suspecting CACS, a spiral CT angiography was requested. The exam showed the MAL crossing anteriorly to the

celiac artery (CA) and the sagittal and the tridimensional reconstructions demonstrated the CA narrowing due to compression, while the superior mesenteric artery (SMA) was normal (figure 1-2)

The operation was performed under general anaesthesia in reverse Trendelenburg position. After establishing a pneumoperitoneum (set to 12 mm Hg carbon dioxide pressure) and positioning four trocars (three 5 mm and one 10 mm in epigastrium), we performed a wide adhesiolysis to expose the decussation of the crural fibres and the MAL. The MAL was divided with a 10 mm Harmonic

No financial

Figure 1
Spiral CT
angiography.

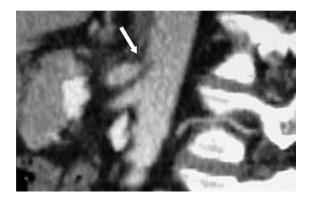

Scalpel (Ethicon-Johnson & Johnson, New Brunswick, NJ), releasing the celiac axis.

The surgical time was 130 minutes, without significant blood losses. At 3-months follow-up, the CT-scan demonstrated no evidence of CACS with complete recovery. Actually he restored his normal activity as a runner.

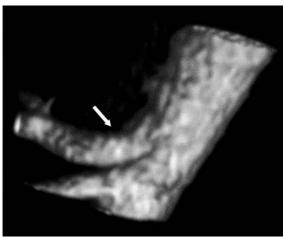

Figure 2
Extrinsic compression of the celiac axis during expiration.

Discussion

A CACS due to MAL is a rare anomaly of the abdominal vessels first described by Harjola in 1963, with a case of untreatable chronic abdominal pain in a young woman [1]. In the following published series the patients were generally young and presented usually postprandial epigastric pain and weight loss. In these patients the MAL compressed the celiac axis during expiration, with partial relief with inspiration. The treatment consists in the surgical division of the MAL with the adequate assessment of the artery after decompression for adequacy of flow. Traditionally the open surgical treatment with careful monitoring of the patency of the celiac artery after its release is the best approach [5]. In 2000 Roayaie et al. first proposed the laparoscopic treatment such as a valid alternative. Dordoni et al. in 2002 and Carbonell et al. in 2005 presented two other cases successfully treated [4, 6–7]. To our knowledge this is the fourth case presented.

Our results confirm these preliminary results, in terms of duration of surgery, intraoperative safety and postoperative success. In particular in

this case we retained the laparoscopy which is ideal for young sportive patients in view of little postoperative pain and faster recovery.

Other advantages of the minimally invasive approach are the imaging magnification of the surgical theatre, decreased intraoperative blood losses, small risk of cardiopulmonary complications, fewer adhesions, cosmetic benefits and a shorter hospital stay.

In conclusion, waiting for additional cases or larger series, we promote this novel approach as a valid alternative to traditional surgery, especially in young sportive people.

Correspondence:
Emanuele Baldassarre, MD
UB Urologia
Ospedale Regionale della Valle d'Aosta
Viale Ginevra, 3
11100 Aosta
Italy
E-Mail: ebaldas@tiscali.it

References

- 1 Harjola PT. A rare obstruction of the coeliac artery. Ann Chir Gynaecol Fenniae. 1963;52:547–50.
- 2 Menskin PB, van Petersen AS, Kolkman JJ, Otte JA, Huisman AB, Geelkerken RH. Gastric exercise tonometry: the key investigation in patients with suspected celiac artery compression syndrome. J Vasc Surg. 2006;44:277–81.
- 3 Park CM, Chung JW, Kim HB, Shin SJ, Park JH. Celiac axis stenosis: incidence and etiologies in asymptomatic individuals. Horean J Radiol. 2001;2:8–13.
- 4 Dordoni L, Tshomba Y, Giacomelli M, Jannello AM, Chiesa R. Celiac artery compression sindrome: successful laparoscopic treatment. A case report. Vasc Endovasc Surg. 2002;36:317–21.
- 5 Takach TJ, Livesay JJ, Reul GJ. Celiac compression sindrome: tailored therapy based on intraoperative findings. J Am Coll Surg. 1996:183:519–23.
- 6 Roayaie S, Jossart G, Gilitz D, Lamparello P, Hollier L, Gagner M. Laparoscopic release of celiac artery compression syndrome facilitated by laparoscopic ultrasound scanning to confirm restoration of flow. J Vasc Surg. 2000;32:814–7.
- 7 Carbonell AM, Kercher KW, Heniford BT, Matthews BD. Multimedia article. Laparoscopic management of median arcuate ligament syndrome. Surg Endosc. 2005;19:729.

Established in 1871

Formerly: Schweizerische Medizinische Wochenschrift

Swiss Medical Weekly

Official journal of the Swiss Society of Infectious diseases, the Swiss Society of Internal Medicine and the Swiss Respiratory Society

The many reasons why you should choose SMW to publish your research

What Swiss Medical Weekly has to offer:

- SMW's impact factor has been steadily rising. The 2005 impact factor is 1.226.
- Open access to the publication via the Internet, therefore wide audience and impact
- Rapid listing in Medline
- LinkOut-button from PubMed with link to the full text website http://www.smw.ch (direct link from each SMW record in PubMed)
- No-nonsense submission you submit a single copy of your manuscript by e-mail attachment
- Peer review based on a broad spectrum of international academic referees
- Assistance of our professional statistician for every article with statistical analyses
- Fast peer review, by e-mail exchange with the referees
- Prompt decisions based on weekly conferences of the Editorial Board
- Prompt notification on the status of your manuscript by e-mail
- Professional English copy editing
- No page charges and attractive colour offprints at no extra cost

Editorial Board

Prof. Jean-Michel Dayer, Geneva

Prof. Peter Gehr, Berne

Prof. André P. Perruchoud, Basel

Prof. Andreas Schaffner, Zurich

(Editor in chief)

Prof. Werner Straub, Berne

Prof. Ludwig von Segesser, Lausanne

International Advisory Committee

Prof. K. E. Juhani Airaksinen, Turku, Finland Prof. Anthony Bayes de Luna, Barcelona, Spain

Prof. Hubert E. Blum, Freiburg, Germany

Prof. Walter E. Haefeli, Heidelberg, Germany

Prof. Nino Kuenzli, Los Angeles, USA

Prof. René Lutter, Amsterdam,

The Netherlands

Prof. Claude Martin, Marseille, France

Prof. Josef Patsch, Innsbruck, Austria

Prof. Luigi Tavazzi, Pavia, Italy

We evaluate manuscripts of broad clinical interest from all specialities, including experimental medicine and clinical investigation.

We look forward to receiving your paper!

Guidelines for authors: http://www.smw.ch/set_authors.html



All manuscripts should be sent in electronic form, to:

EMH Swiss Medical Publishers Ltd. SMW Editorial Secretariat Farnsburgerstrasse 8 CH-4132 Muttenz

Manuscripts: sub Letters to the editor: lett Editorial Board: red Internet: http

submission@smw.ch letters@smw.ch red@smw.ch http://www.smw.ch