Bilateral black eyes, "raccoon's eyes" resulting from plucking of eyebrows

Tolga Kandogan, Levent Aydar, Burcu Yalciner

SSK Izmir Hospital, Department of Otolaryngology and Head-Neck Surgery, Izmir, Turkey

A black eye, "raccoon's eyes" is caused when blood collects in the space round the eye. It is a common result of injury to the face or head, but may also arise without any kind of injury. It may signify more serious injuries or illnesses.

Pain and swelling round the eyes are the most common signs and symptoms of patients with raccoon's eyes. Serious visual problems are less common. In this paper we present a case of raccoon's eyes which resulted directly from plucking of eyebrows.

A 38-year-old female patient reported to the ORL outpatient clinic with bilateral bruises and red-purple discolouration round the eyes (figure 1) which had developed within a few hours of eyebrow plucking for pain nor cosmetic purposes. Neither swelling round the eyes nor visual disturbances were present. The patient had no known acute or chronic diseases. This was not the first time she had plucked her eyebrows, nor had she known allergies. Neurological and medical tests, blood biochemistry, CT and MRI of the head and neck were normal. The raccoon's eyes disappeared gradually within 15 days. She was followed up for one year but no medical pathology was observed. We assume that this case of raccoon's eyes developed through the tiny traumas to the eyebrows during plucking.

Raccoon's eyes is a common complication of basal skull fractures resulting from blood tracking along tissue plains into periorbital tissues. Severe maxillofacial trauma, thoracic crush injury and acute subdural bleeding are also known to cause raccoon's eyes [1].

Migraine and trigeminal autonomic cephalalgia may likewise cause raccoon's eyes [2]. This cephalalgia is associated with

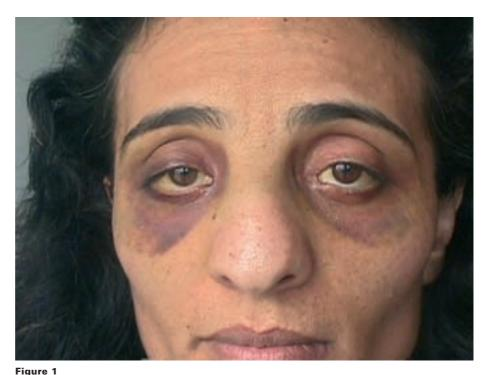

Patient with raccoon's eyes. This picture was taken 1 day after plucking of eyebrows. The patient has given her consent for the publication of this article and the picture.

headache, palpebral oedema, periorbital ecchymosis, lacrimation, nasal congestion, rhinorrhoea, severe labile hypertension and behavioural disturbances.

In cardiac amyloidosis, fatigue, weakness and macroglossia may be present in addition to raccoon's eyes [3]. Patients with Kaposi's sarcoma may also present with raccoon's eyes [4]. In a reported case the patient complained of facial and periorbital oedema with raccoon's eyes. Raccoon's eyes may be an initial sign in multiple myeloma [5].

Raccoon's eyes are usually an initial or concomitant symptom in a few diseases in addition to head, neck and thoracic trauma, but, as in this case, the cause cannot always be exactly clarified.

Correspondence: Tolga Kandogan İnönü caddesi 404/12 35290 İzmir Turkey E-Mail: tolga.kandogan@veezy.com

References

- 1 Driscoll P, Skinner D. Initial assessment and management. In Skinner D, Driscoll P, Earlam R (eds): ABC of Major Trauma. Cambridge, Cambridge University Press, 1991, pp 1–7.
- 2 Attanasio A, D'Amico D, Frediani F, et al. Trigeminal autonomic cephalgia with periorbital ecchymosis, ocular hemorrhage, hypertension and behavioral alterations. Pain 2000;88:109–12.
- 3 Dubrey SW, Cha K, Anderson J, Chamarthi B, Reisinger J, Skinner M, Falk RH. The clinical features of immunoglobulin light-chain (AL) amyloidosis with heart involvement. QJM 1998;91: 141–57.
- 4 Schwartz RA, Spicer MS, Thomas I, Janniger CK, Lambert WC. Ecchymotic Kaposi's sarcoma. Cutis. 1995;56:104–6.
- 5 Loo H, Forman WB, Levine MR, Crum ED, Rassiga AL. Periorbital ecchymoses as the initial sign in multiple myeloma. Ann Ophthalmol 1982;14: 1066–8.



The many reasons why you should choose SMW to publish your research

What Swiss Medical Weekly has to offer:

- SMW's impact factor has been steadily rising, to the current 1.537
- Open access to the publication via the Internet, therefore wide audience and impact
- Rapid listing in Medline
- LinkOut-button from PubMed with link to the full text website http://www.smw.ch (direct link from each SMW record in PubMed)
- No-nonsense submission you submit a single copy of your manuscript by e-mail attachment
- Peer review based on a broad spectrum of international academic referees
- Assistance of our professional statistician for every article with statistical analyses
- Fast peer review, by e-mail exchange with the referees
- Prompt decisions based on weekly conferences of the Editorial Board
- Prompt notification on the status of your manuscript by e-mail
- Professional English copy editing
- No page charges and attractive colour offprints at no extra cost

Editorial Board

Prof. Jean-Michel Dayer, Geneva

Prof. Peter Gehr, Berne

Prof. André P. Perruchoud, Basel

Prof. Andreas Schaffner, Zurich

(Editor in chief)

Prof. Werner Straub, Berne

Prof. Ludwig von Segesser, Lausanne

International Advisory Committee

Prof. K. E. Juhani Airaksinen, Turku, Finland Prof. Anthony Bayes de Luna, Barcelona, Spain

Prof. Hubert E. Blum, Freiburg, Germany Prof. Walter E. Haefeli, Heidelberg, Germany

Prof. Nino Kuenzli, Los Angeles, USA

Prof. René Lutter, Amsterdam,

The Netherlands

Prof. Claude Martin, Marseille, France

Prof. Josef Patsch, Innsbruck, Austria

Prof. Luigi Tavazzi, Pavia, Italy

We evaluate manuscripts of broad clinical interest from all specialities, including experimental medicine and clinical investigation.

We look forward to receiving your paper!

Guidelines for authors: http://www.smw.ch/set_authors.html

Impact factor Swiss Medical Weekly

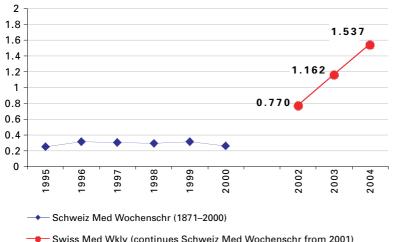

Swiss Med Wkly (continues Schweiz Med Wochenschr from 2001)



All manuscripts should be sent in electronic form, to:

EMH Swiss Medical Publishers Ltd. SMW Editorial Secretariat Farnsburgerstrasse 8 CH-4132 Muttenz

Manuscripts: Letters to the editor: Editorial Board: Internet:

submission@smw.ch letters@smw.ch red@smw.ch http://www.smw.ch