Swiss Medical Weekly

Formerly: Schweizerische Medizinische Wochenschrift An open access, online journal • www.smw.ch

Original article | Published 21 December 2018 | doi:10.4414/smw.2018.14699 Cite this as: Swiss Med Wkly. 2018;148:w14699

Hepatic manifestations of Wilson's disease: 12-year experience in a Swiss tertiary referral centre

Vieira Barbosa Joana^a, Fraga Montserrat^a, Saldarriaga Joan^b, Hiroz Philippe^a, Giostra Emiliano^c, Sempoux Christine^b, Ferenci Peter^d, Moradpour Darius^a

^a Division of Gastroenterology and Hepatology, Centre Hospitalier Universitaire Vaudois, University of Lausanne, Switzerland

^b Institute of Pathology, Centre Hospitalier Universitaire Vaudois, University of Lausanne, Switzerland

^c Division of Gastroenterology and Hepatology, Geneva University Hospitals, Switzerland

^d Division of Gastroenterology and Hepatology, Department of Internal Medicine III, Medical University of Vienna, Austria

Summary

BACKGROUND AND AIM: Wilson's disease is an inherited disorder of hepatic copper metabolism, leading to the accumulation of copper in the liver as well as the brain, cornea and other organs. Here, we describe the adult cases of hepatic Wilson's disease diagnosed at the Division of Gastroenterology and Hepatology of the University Hospital Lausanne, Switzerland between September 2004 and August 2016. CONCLUSIONS: The clinical presentation of hepatic Wilson's disease is highly variable. Three out of 10 patients were diagnosed at an age >35 years. A high index of suspicion in clinically compatible situations is key.

Keywords: acute liver failure, ATP7B, cirrhosis, chelator treatment, copper, Leipzig score, liver disease, liver transplantation

Introduction

METHODS: Clinical manifestations, results of diagnostic tests, management and outcomes of adult patients with hepatic Wilson's disease were assessed based on standardised medical records. In addition, liver histology was reviewed and the lesional patterns were recorded.

RESULTS: Ten new adult cases of hepatic Wilson's disease were diagnosed in our centre between September 2004 and August 2016. Male to female ratio was 1:1 and median age at diagnosis was 26 (range 18-56) years. Four patients presented with acute liver failure, four with persistently elevated liver function tests, and two with decompensated cirrhosis; none had neurological manifestations. Only one patient had a Kayser-Fleischer corneal ring. Median ceruloplasmin level at diagnosis was 0.13 (range <0.03–0.30) g/l, median 24-hour urinary copper excretion was 2.8 (range 0.3-77.3) µmol, and median hepatic copper concentration was 789 (range 284-1677) µg/ g. At least one mutation in the ATP7B gene was identified in eight patients. Allelic frequency of the common H1069Q mutation was 19%. Leipzig score was ≥5 in all patients. Three patients presenting with acute liver failure and the two with decompensated cirrhosis underwent successful liver transplantation. One patient with acute liver failure recovered under chelation therapy, as predicted by a Dhawan score <11. D-penicillamine was used as firstline chelator treatment, with a subsequent switch to trientine due to adverse effects in three out of six patients.

Wilson's disease is a rare, autosomal-recessive, inherited disorder of hepatic copper metabolism with a worldwide prevalence of 1:30,000 [1-4]. It is caused by mutations of the ATP7B gene, leading to copper accumulation in hepatocytes and extrahepatic organs such as the brain and the cornea. The ATP7B gene encodes a copper-transporting Ptype adenosine triphosphatase, which is expressed in hepatocytes and transports copper into the trans-Golgi network where it is either incorporated into apo-ceruloplasmin for the synthesis of functional ceruloplasmin or secreted into the bile. Under normal conditions, copper homeostasis is ensured by biliary excretion, since dietary consumption and absorption exceed metabolic needs. Loss of ATP7B function results in hepatic copper accumulation, leading to liver and/or neurological damage, with a fatal outcome possible if left untreated [1–4].

The clinical hallmark of Wilson's disease is the combination of liver disease, neurologic symptoms and a Kayser-Fleischer corneal ring. However, the diagnosis of Wilson's disease can be difficult, as clinical presentations vary widely and a Kayser-Fleischer ring is often absent, especially in the case of predominant liver disease [5]. Determination of intrahepatic copper content is considered the gold standard to reach a diagnosis of Wilson's disease, but also has certain limitations. Molecular testing for *ATP7B* mutations plays a key role in the diagnosis of Wilson's disease but is difficult due to the length of the gene and the large number of mutations identified so far. The most common mutation

Correspondence:

Daris Moradpour, MD, Division of Gastroenterology and Hepatology, Centre Hospitalier Universitaire Vaudois, Rue du Bugnon 46, CH-1011 Lausanne, Darius.Moradpour@chuv.ch

Swiss Medical Weekly \cdot PDF of the online version \cdot www.smw.ch

in Europe is H1069Q. Nevertheless, the *ATP7B* genotype does not allow predictions of the natural history and severity of Wilson's disease [1, 2].

Histology is highly variable, ranging from mild to severe chronic hepatitis, from simple steatosis to prominent steatohepatitis features, or showing confluent necrosis in fulminant cases. Progressively, increasing stages of fibrosis as well as macronodular cirrhosis are observed. Glycogenated nuclei, portal inflammation and steatosis are almost always present, although sometimes very mild, and there is often marked variability in nuclear size. Copper deposition, as identified by special stains, does not rule out the diagnosis and is not always found [6, 7].

Medical therapy with chelators (D-penicillamine or trientine) or zinc prevents disease progression and the development of hepatic and/or neurological complications. Liver transplantation represents a curative option [8].

Here, we describe the clinical manifestations, results of diagnostic tests, management and outcomes of the adult patients with a new diagnosis of hepatic Wilson's disease made in our centre between September 2004 and August 2016. We demonstrate that the clinical presentation of hepatic Wilson's disease is highly variable. Thus, improved awareness is key to the early recognition of the disease and, therefore, its optimal management and prognosis.

Patients and methods

Study population and design

Using standardised medical records, we collected clinical, laboratory and histological data of all patients with a new diagnosis of Wilson's disease made in the Division of Gastroenterology and Hepatology of the University Hospital Lausanne (Centre Hospitalier Universitaire Vaudois, CHUV) between September 2004 and August 2016. The CHUV is a tertiary referral centre, with approximately 10,000 gastroenterology and hepatology outpatient consultations per year, as well as a very active inpatient consulttion service. We closely collaborate with the Geneva University Hospitals (Hôpitaux Universitaires de Genève) in a joint liver transplant program. This study was approved by the Institutional Ethics Committee of the University of Lausanne and informed consent was obtained from the participants.

Clinical and laboratory analyses

Diagnosis of Wilson's disease was based on a combination of clinical symptoms and signs, laboratory tests, including genetic analyses, and histological evaluation. Physical examination included neurological and psychiatric evaluation. Moreover, all patients were examined for the presence of a Kayser-Fleischer ring by an expert ophthalmologist.

Standard clinical chemistry and haematological analyses were complemented by serologic and, if appropriate, molecular testing for hepatitis A, B, C and E; determination of autoantibodies related to autoimmune hepatitis; and measurement of serum ferritin and transferrin saturation as well as α 1-antitrypsin. Abdominal ultrasound, including Doppler evaluation, was also performed systematically. Liver biopsies were performed either percutaneously or, where appropriate, via the transjugular route. The Leipzig score [9] was used to ascertain Wilson's disease diagnosis. It comprises the following parameters: Kayser-Fleischer ring (2 or 0 points for present or absent respectively), neurological symptoms (2, 1 or 0 points for severe, mild or absent respectively), serum ceruloplasmin (2, 1 or 0 points for <0.1 g/l, 0.1-0.2 g/l or normal [>0.2 g/ 1] respectively), Coombs-negative haemolytic anaemia (1 or 0 for present or absent respectively), liver copper content (2, 1 or -1 points for >250 µg/g, 50–250 µg/g or normal [<50 µg/g] respectively), urinary copper excretion (2, 1 or 0 points for >1.6 µmol/24 h, 0.8-1.6 µmol/24 h or normal [<0.8 µmol/24 h]), and ATP7B mutation analysis (4, 1 or 0 points for mutations detected on both chromosomes, a mutation detected on one chromosome or no mutations detected respectively). A score of four was considered diagnostic for Wilson's disease.

The Dhawan score [10], based on serum bilirubin, international normalised ratio, aspartate aminotransferase (AST), albumin and white blood cell count, was used to determine the prognosis and probability of survival without liver transplantation in patients with acute liver failure. A score \geq 11 predicts a high probability of death without liver transplantation.

Mutation analysis

ATP7B mutation H1069Q, which is the most common European mutation, was detected by PCR [11]. In the absence of a homozygote mutation, we analysed all *ATP7B* exons using amplification with published primers [12] by denaturing high performance liquid chromatography (WAVE MD System Model 4000; Transgenomics, Crewe, UK). All exons with possible mutations were Sanger sequenced using the ABI Prism 310 Genetic Analyzer (Perkin Elmer, Norwalk, CT) until 2012 and using the 3500 Genetic Analyzer (Applied Biosystems, Foster City, CA) thereafter. For the patients in whom we did not identify any mutation, all exons were sequenced. Multiplex ligation-dependent probe amplification was performed with SALSA MLPA P098 for Wilson's disease (MRC-Holland, Amsterdam, NL) for the detection of large deletions.

Histological evaluation

After 24 h of formalin fixation followed by paraffin embedding, biopsies were cut at 4 μ m and routinely stained with haematoxylin-cosin, Masson's trichrome, Prussian blue, periodic acid Schiff-diastase and reticulin. The presence of inflammation, necrosis, fat, iron, architectural distortion and fibrosis was recorded. In addition, rhodanine and orcein stains were performed in order to identify copper granules and copper-binding protein respectively.

Results

Clinical features, laboratory results and the Leipzig score at the time of presentation are summarised in table 1. Ten adult patients were newly diagnosed with Wilson's disease between September 2004 and August 2016. All presented with exclusive hepatic forms of the disease.

Clinical presentation

Five patients were women and five men. Median age at diagnosis was 26 years (range 18–56 years). Notably three

patients were older than 35 years at diagnosis. Clinical presentation was highly variable. Four patients presented with acute liver failure, four with persistently elevated liver function tests, and two with decompensated cirrhosis. Patient 8 is the sister of patient 3. None of the patients had neurological manifestations. Only one patient presented a Kayser-Fleischer corneal ring. Time from initial presentation to diagnosis varied between a few hours for patients presenting with typical laboratory features in a context of acute liver failure and 20 years for patient 7.

Laboratory parameters

Standard laboratory tests

Median AST at diagnosis was 122 U/l (range 32-161 U/l) and median ALT was 90 U/l (range 40-317 U/l). AST:ALT ratio was >1 in six patients. Median alkaline phosphatase (ALP) was 94 U/l (range 15–253 U/l). In the cases with acute liver failure, ALP was low in all patients and inferior to the normal range in two; transaminases were only mildly elevated, with an AST:ALT ratio >1 in all patients and a ratio >2 in two (table 2).

Copper metabolism

Median serum ceruloplasmin level at diagnosis was 0.13 g/l (range <0.03–0.30 g/l); only one patient had a normal level. Median 24-h urinary copper excretion was 2.8 µmol (range 0.3–77.3 µmol); only one patient had a urinary copper excretion <1.6 µmol/24 h. Median hepatic copper content was 789 µg/g (range, 284–1677 µg/g) and all patients had a concentration >250 µg/g. Median non-ceruloplasmin-bound serum copper was 365 µg/l (range 14–546 µg/l) and it was <150 µg/l in two patients.

Genetic testing

Molecular analysis of the *ATP7B* gene was performed in all patients. At least one mutation in the *ATP7B* gene was identified in eight patients. Allelic frequency of the common H1069Q mutation was 19%. In patient 9, a young lady presenting with the typical clinical, laboratory and histological features of Wilson's disease-related acute liver failure, and in patient 10, a 44-year-old man presenting with decompensated cirrhosis, no *ATP7B* mutation could be identified.

Histology

The histological patterns observed in this series are summarised in table 3. Five patients showed chronic hepatitis as a predominant pattern, ranging from mild to moderate, or even severe in one patient (fig. 1A), associated with advanced fibrosis in one and with cirrhosis in three patients. Macrovesicular steatosis was prominent in two patients, including one showing features of steatohepatitis with mild fibrosis (fig. 1B). One patient had a pattern of multifocal necrosis on a background of fibrosis (fig. 1C). Copper granules and copper-binding proteins were observed in this latter case as well as in the three patients with cirrhosis. Glycogenated nuclei were present in all cases.

Diagnosis

The Leipzig score was \geq 5 in all patients, confirming the diagnosis of Wilson's disease.

Management and outcome

The treatment and outcomes of the patients are summarised in table 4. All patients are alive. Of the four patients presenting with acute liver failure, three were transplanted with excellent outcomes. Patient 5 was treated with a copper chelating agent and recovered without liver trans-

Pt	Sex	Age at P/D	Clinical presentation	Kayser- Fleischer ring	CP (g/l)	S Cu (µg/l)	24 h U Cu (µmol)	H Cu (µg/g)	APT7B mutation	Leipzig score
1	F	31/37	Cirrhosis	No	0.30	393	2.5	284	R969Q/R969Q	8
2	М	22/22	Acute liver failure	Yes	0.13	546	60	789	H1069Q/n.i.	9
3	F	22/22	Acute liver failure	No	0.11	n.a.	77.3	n.a.	H1069Q/n.i.	(5)
4	М	25/25	Elevated LFTs	No	0.03	14	2.2	402	M645R/D1306Y	10
5	F	30/30	Acute liver failure	No	0.18	433	62	1049	R616Q/A1140V	10
6	М	18/18	Elevated LFTs	No	0.17	95	22	757	L979Q/n.i.	6
7	М	36/56	Elevated LFTs	No	<0.03	n.a.	0.3	426	T977M/A1074T	8
8	F	25/27	Elevated LFTs	No	0.11	163	1.9	911	H1069Q/n.i.	6
9	F	18/18	Acute liver failure	No	0.05	499	n.a.	1677	n.i.	(5)
10	М	37/44	Cirrhosis	No	0.17	337	2.8	852	n.i.	5

Table 1: Characteristics of patients with Wilson disease.

24 h U Cu = 24-hour urinary copper excretion; age at P/D = age at presentation/diagnosis; ALP = alkaline phosphatase; CP = ceruloplasmin; H Cu = intrahepatic copper content; LFTs = liver function tests; n.a. = not available; n.i. = none identified; Pt = patient; S Cu = non-ceruloplasmin-bound serum copper. Leipzig scores in parentheses are based on incomplete diagnostic datasets.

Pt	AST (U/I)	ALT (U/I)	AST:ALT Ratio	ALP (U/I)	Bilirubin (µmol/ I)	ALP:total bilirubin ra- tio	INR	Hb (g/l)	Dhawan score
2	154	140	1.1	60	364	0.2	3.6	103	13
3	123	42	2.9	23	250	0.1	2.4	85	13
5	156	97	1.6	109	69	1.6	2.2	98	10
9	161	59	2.7	15	175	0.1	3.5	66	16

ALP = alkaline phosphatase; ALT = alanine aminotransferase; AST = aspartate aminotransferase; Hb = haemoglobin; INR = international normalised ratio. A Dhawan score ≥11 is associated with a high probability of death without liver transplantation.

Swiss Medical Weekly · PDF of the online version · www.smw.ch

plantation, as predicted by a Dhawan score <11 (see table 2).

Of the six patients presenting with chronic forms of the disease, four were treated with D-penicillamine and two with zinc as first-line treatment. D-penicillamine had to be replaced by trientine in three patients because of hematologic adverse effects (predominantly neutropenia). Chelation therapy did not allow for recovery of the two patients

Table 3: Histological lesional patterns.	Table 3	3: Hi	istologica	l lesional	patterns.
--	---------	-------	------------	------------	-----------

Pt	Clinical presenta- tion	Histology
1	Cirrhosis	Cirrhosis and moderate chronic hepatitis, copper +
2	Acute liver failure	Advanced fibrosis and severe chronic hepatitis
3	Acute liver failure	n.a.
4	Elevated LFTs	Steatosis
5	Acute liver failure	Cirrhosis and moderate chronic hepatitis, copper +
6	Elevated LFTs	Mild chronic hepatitis, no fibro- sis
7	Elevated LFTs	n.a.
8	Elevated LFTs	Steatohepatitis
9	Acute liver failure	Multifocal necrosis, advanced fibrosis, copper +
10	Cirrhosis	Cirrhosis and moderate chronic hepatitis, copper +

LFTs = liver function tests; n.a. = not available; Pt = patient.

Pt	Medical treat- ment	Liver trans- plantation	Outcome
1	D-penicillamine \rightarrow trientine	Yes	Excellent
2	D-penicillamine	Yes	Excellent
3	none	Yes	Excellent
4	Zinc acetate \rightarrow D-penicillamine	No	Normal LFTs
5	D-penicillamine → trientine	No	Excellent
6	D-penicillamine	No	Normal LFTs
7	Zinc acetate \rightarrow D-penicillamine	No	Normal LFTs
8	D-penicillamine	No	Normal LFTs
9	none	Yes	Excellent
10	D-penicillamine → trientine	Yes	Excellent

LFTs = liver function tests; Pt = patient.

who presented initially with decompensated cirrhosis, both of whom were >35 years old at the time of diagnosis. Thus, patients 1 and 10 underwent liver transplantation. Patient 7, in whom diagnosis was made at age 56 in the context of persistently elevated liver function tests, stopped treatment and is currently stable.

Discussion

Ten adult patients with hepatic Wilson's disease were diagnosed in the Division of Gastroenterology and Hepatology of the CHUV between September 2004 and August 2016. Our study underlines the challenge of establishing Wilson's disease diagnosis, not only because it is a rare condition but also because the clinical, laboratory and histological manifestations are highly variable. As shown in our study, prompt recognition of the disease plays a key role in the management of patients, as hepatic and neurological damage can develop rapidly [1–4].

In our cohort, all patients had exclusive hepatic presentation. Median age was 26 years. The oldest patient, patient 7, was 56 years old at diagnosis. Patients with Wilson's disease usually become symptomatic between the ages of 5 and 35 years, with earlier onset of symptoms for hepatic disease, and neurological and psychiatric manifestations appearing later [1, 2]. However, cases of later onset Wilson's disease have been described [13, 14]. Given its highly variable presentation, Wilson's disease should be considered in any patient presenting with unclear hepatic or neurologic disease, independently of age [14].

Four patients presented with acute liver failure and the other six with chronic forms (persistently elevated liver function tests or decompensated cirrhosis). In a retrospective study including 30 patients with Wilson's disease, 22 presented with chronic forms and 8 with acute liver failure, with a mean age at diagnosis of 21 years [15]. In another study including 163 patients with WD, 137 were symptomatic at diagnosis, 26 were diagnosed by family screening and 8 presented with acute liver failure [16].

As stated above, the diagnosis of Wilson's disease is not always straightforward. In our patients, Wilson's disease was suspected in the presence of a clinical presentation and compatible laboratory tests, and confirmed by the results of intrahepatic copper determination and genetic analyses. Intrahepatic copper is considered the best biochemical test

Fig. 1: Histological patterns observed in patients with Wilson's disease. (A) Severe chronic hepatitis characterised by numerous inflammatory cells in the portal tracts, interface hepatitis and advanced fibrosis (patient 10, haematoxylin-eosin, × 10). Copper granules can be identified in the cytoplasm of periportal hepatocytes (insert, rhodanine stain, × 40). (B) Steatohepatitis with macrovesicular steatosis, ballooned hepatocytes and mild inflammation and fibrosis (patient 8, haematoxylin-eosin, × 10). (C) Multifocal necrosis (patient 9, hematoxylin-eosin, × 10).

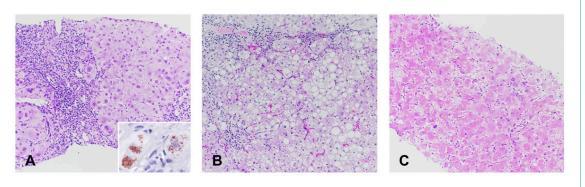

Swiss Medical Weekly · PDF of the online version · www.smw.ch

for Wilson's disease [1, 2]. All our patients presented with an intrahepatic copper content >250 μ g/g. Another instrument that was shown to provide good diagnostic accuracy in the diagnosis of Wilson's disease is the Leipzig score [1]. It is based on clinical symptoms and signs, laboratory tests and mutation analysis. A score >4 is considered diagnostic for Wilson's disease [17]. The Leipzig score was \geq 5 in all our patients.

In the cases with acute liver failure due to Wilson's disease, the decision to start chelation treatment or to evaluate patients for liver transplantation should not await the results of laboratory investigations documenting disturbed copper metabolism [18]. Indeed, Korman et al. demonstrated that an ALP:total bilirubin ratio <4 in patients with acute liver failure is, as an initial screening tool, highly sensitive and specific for Wilson's disease (94% and 96%, respectively) [19]. Moreover, when combined with an AST:ALT ratio >2.2, sensitivity and specificity increase up to 100%. In our cohort, we observed that all patients with acute liver failure presented an ALP:total bilirubin ratio <4 and two of the four had an AST:ALT ratio >2.2.

Genetic analyses revealed at least one *ATP7B* mutation in eight patients. Allelic frequency of H1069Q, the most common mutation in Europe [20], was 19%. In a retrospective study of 117 patients with Wilson's disease, the most frequent ATP7B mutation was H1069Q, with an allelic frequency of 54% [21]. However, there are more than 500 reported mutations, and most patients are compound heterozygotes. On this background, genetic analyses are sometimes inconclusive [22].

No mutation was identified in patients 9 and 10, as described in earlier studies [16]. One explanation could be that genes other than ATP7B have a role in copper metabolism, resulting in copper accumulation when mutated. Moreover, mutations in introns or regulatory elements may affect ATP7B gene expression [23]. More advances in this area are needed.

Most of our patients presented an excellent outcome. However, the two patients who presented with decompensated cirrhosis at the age of 37 and 44 years (patients 1 and 10 respectively) did not recover on chelation therapy, indicating that the disease was too advanced. Both were successfully transplanted. Wilson's disease, if treated early, has a good prognosis, with survival rates similar to the general population [16, 22]. As first-line treatment, six patients were treated with D-penicillamine and two patients with zinc. Treatment was readjusted in five patients. Three of the six patients (50%) treated initially with D-penicillamine developed hematologic adverse effects and had to be switched to trientine. Adverse effects of D-penicillamine requiring a change in therapy have been reported to occur in approximately 30% of patients [24]. We did not register any significant adverse effect of trientine.

In conclusion, Wilson's disease is a rare but potentially fatal disease that should always be included in the differential diagnosis of patients with acute or chronic liver disease. Our study underlines the variability in presentation and the challenge in establishing a diagnosis of Wilson's disease in some patients. The Leipzig score was confirmed to be very useful for this purpose. Timely diagnosis is important to avert progression of liver disease and to stratify patients presenting with acute liver failure for liver transplantation.

Disclosure statement

No financial support and no other potential conflict of interest relevant to this article was reported.

References

- European Association for Study of Liver. EASL Clinical Practice Guidelines: Wilson's disease. J Hepatol. 2012;56(3):671–85. doi: http://dx.doi.org/10.1016/j.jhep.2011.11.007. PubMed.
- 2 Roberts EA, Schilsky ML; American Association for Study of Liver Diseases (AASLD). Diagnosis and treatment of Wilson disease: an update. Hepatology. 2008;47(6):2089–111. doi: http://dx.doi.org/10.1002/ hep.22261. PubMed.
- 3 Gitlin JD. Wilson disease. Gastroenterology. 2003;125(6):1868–77. doi: http://dx.doi.org/10.1053/j.gastro.2003.05.010. PubMed.
- 4 Ala A, Walker AP, Ashkan K, Dooley JS, Schilsky ML. Wilson's disease. Lancet. 2007;369(9559):397–408. doi: http://dx.doi.org/10.1016/ S0140-6736(07)60196-2. PubMed.
- 5 Steindl P, Ferenci P, Dienes HP, Grimm G, Pabinger I, Madl C, et al. Wilson's disease in patients presenting with liver disease: a diagnostic challenge. Gastroenterology. 1997;113(1):212–8. doi: http://dx.doi.org/ 10.1016/S0016-5085(97)70097-0. PubMed.
- 6 Stromeyer FW, Kamal GI, Gerber MA, Mathew T. Ground-glass cells in hepatocellular carcinoma. Am J Clin Pathol. 1980;74(3):254–8. doi: http://dx.doi.org/10.1093/ajcp/74.3.254. PubMed.
- 7 Johncilla M, Mitchell KA. Pathology of the liver in copper overload. Semin Liver Dis. 2011;31(3):239–44. doi: http://dx.doi.org/10.1055/ s-0031-1286055. PubMed.
- 8 Schilsky ML. Wilson disease: Diagnosis, treatment, and follow-up. Clin Liver Dis. 2017;21(4):755–67. doi: http://dx.doi.org/10.1016/ j.cld.2017.06.011. PubMed.
- 9 Ferenci P, Caca K, Loudianos G, Mieli-Vergani G, Tanner S, Sternlieb I, et al. Diagnosis and phenotypic classification of Wilson disease. Liver Int. 2003;23(3):139–42. doi: http://dx.doi.org/10.1034/ j.1600-0676.2003.00824.x. PubMed.
- 10 Dhawan A, Taylor RM, Cheeseman P, De Silva P, Katsiyiannakis L, Mieli-Vergani G. Wilson's disease in children: 37-year experience and revised King's score for liver transplantation. Liver Transpl. 2005;11(4):441–8. doi: http://dx.doi.org/10.1002/lt.20352. PubMed.
- 11 Maier-Dobersberger T, Ferenci P, Polli C, Balać P, Dienes HP, Kaserer K, et al. Detection of the His1069Gln mutation in Wilson disease by rapid polymerase chain reaction. Ann Intern Med. 1997;127(1):21–6. doi: http://dx.doi.org/10.7326/0003-4819-127-1-199707010-00004. PubMed.
- 12 Thomas GR, Forbes JR, Roberts EA, Walshe JM, Cox DW. The Wilson disease gene: spectrum of mutations and their consequences. Nat Genet. 1995;9(2):210–7. doi: Erratum in: Nat Genet. 1995;9:451. http://dx.doi.org/10.1038/ng0295-210. PubMed.
- 13 Ala A, Borjigin J, Rochwarger A, Schilsky M. Wilson disease in septuagenarian siblings: Raising the bar for diagnosis. Hepatology. 2005;41(3):668–70. doi: http://dx.doi.org/10.1002/hep.20601. PubMed.
- Ferenci P, Członkowska A, Merle U, Ferenc S, Gromadzka G, Yurdaydin C, et al. Late-onset Wilson's disease. Gastroenterology. 2007;132(4):1294–8. doi: http://dx.doi.org/10.1053/j.gastro.2007.02.057. PubMed.
- 15 Gow PJ, Smallwood RA, Angus PW, Smith AL, Wall AJ, Sewell RB. Diagnosis of Wilson's disease: an experience over three decades. Gut. 2000;46(3):415–9. doi: http://dx.doi.org/10.1136/gut.46.3.415. PubMed.
- 16 Merle U, Schaefer M, Ferenci P, Stremmel W. Clinical presentation, diagnosis and long-term outcome of Wilson's disease: a cohort study. Gut. 2007;56(1):115–20. doi: http://dx.doi.org/10.1136/gut.2005.087262. PubMed.
- 17 Ferenci P. Phenotype-genotype correlations in patients with Wilson's disease. Ann N Y Acad Sci. 2014;1315(1):1–5. doi: http://dx.doi.org/ 10.1111/nyas.12340. PubMed.
- 18 O'Brien A, Williams R. Rapid diagnosis of Wilson disease in acute liver failure: no more waiting for the ceruloplasmin level? Hepatology. 2008;48(4):1030–2. doi: http://dx.doi.org/10.1002/hep.22587. PubMed.
- 19 Korman JD, Volenberg I, Balko J, Webster J, Schiodt FV, Squires RH, Jr, et al.; Pediatric and Adult Acute Liver Failure Study Groups. Screening for Wilson disease in acute liver failure: a comparison of currently available diagnostic tests. Hepatology. 2008;48(4):1167–74. doi: http://dx.doi.org/10.1002/hep.22446. PubMed.
- 20 Ferenci P. Regional distribution of mutations of the ATP7B gene in patients with Wilson disease: impact on genetic testing. Hum Genet.

Swiss Medical Weekly · PDF of the online version · www.smw.ch

2006;120(2):151–9. doi: http://dx.doi.org/10.1007/s00439-006-0202-5. PubMed.

- 21 Bruha R, Marecek Z, Pospisilova L, Nevsimalova S, Vitek L, Martasek P, et al. Long-term follow-up of Wilson disease: natural history, treatment, mutations analysis and phenotypic correlation. Liver Int. 2011;31(1):83–91. doi: http://dx.doi.org/10.1111/j.1478-3231.2010.02354.x. PubMed.
- 22 Ferenci P. Wilson's Disease. Clin Gastroenterol Hepatol. 2005;3(8):726–33. doi: http://dx.doi.org/10.1016/ S1542-3565(05)00484-2. PubMed.
- 23 Gupta A, Das S, Ray K. A glimpse into the regulation of the Wilson disease protein, ATP7B, sheds light on the complexity of mammalian apical trafficking pathways. Metallomics. 2018;10(3):378–87. doi: http://dx.doi.org/10.1039/C7MT00314E. PubMed.
- 24 Medici V, Trevisan CP, D'Incà R, Barollo M, Zancan L, Fagiuoli S, et al. Diagnosis and management of Wilson's disease: results of a single center experience. J Clin Gastroenterol. 2006;40(10):936–41. doi: http://dx.doi.org/10.1097/01.mcg.0000225670.91722.59. PubMed.