Update on cryptogenic organising pneumonia (idiopathic bronchiolitis obliterans organising pneumonia)

Jean-François Cordier

Hôpital Louis Pradel, Université Claude Bernard, Lyon, France

Summary

Organising pneumonia, defined by intraalveolar buds of connective tissue, may be a disorder secondary to a determined cause (infectious agents, drugs) or occurring in a specific context (as the connective tissue disorders). It may also be a cryptogenic interstitial pneumonia with characteristic clinical and imaging features and especially an excellent response to corticosteroids.

Key words: organising pneumonia; bronchiolitis obliterans organising pneumonia; idiopathic interstitial pneumonias

Introduction

Organising pneumonia is characterised by the presence of buds of granulation tissue in the lumen of the distal pulmonary airspaces (alveoli and alveolar ducts) [1]. Buds of granulation tissue may also be present in the bronchiolar lumen (bronchiolitis obliterans). Although this pathological pattern may be encountered in a variety of inflammatory pulmonary disorders, it is the hallmark of the characteristic clinico-radiological entity of unknown

cause called cryptogenic organising pneumonia (COP), a terminology currently preferred to the other name of this condition, idiopathic bronchiolitis obliterans with organising pneumonia (BOOP).

COP was recognised as a distinct disorder with characteristic features in the 1980s [2–5], and is now accepted as a rare but quite characteristic clinicopathologic entity in pulmonary medicine.

Clinical description

Clinical manifestations [3–9]

Men and women are equally affected and are usually aged between 50 and 60 years.

The onset of symptoms (fever, nonproductive cough, malaise, anorexia and weight loss) is usually subacute. Haemoptysis, bronchorrhea, chest pain, arthralgia and night sweats are uncommon. Dyspnea is usually mild. Symptoms develop over a few weeks (sometimes after a viral-like illness). At physical examination sparse crackles may be present. The diagnosis of COP is usually made only after 6 to 10 weeks, especially after the patient does not improve with antibiotics given for a possible infectious pneumonia.

Imaging [2-6, 8, 10-13]

There are three main types of imaging profiles of COP.

The imaging features of COP are very char-

acteristic in typical cases, and thus strongly suggest the diagnosis when consisting of multiple patchy alveolar opacities with a peripheral and bilateral distribution. The size of the opacities varies from a few centimeters to a whole lobe, and their density from ground glass to consolidation with an air bronchogram.

Other less characteristic imaging patterns consist of either diffuse bilateral infiltrative opacities associating both interstitial opacities and small alveolar opacities, or solitary focal lesions diagnosed at pathological examination of specimen excised in the suspicion of lung carcinoma.

Lung function tests [3, 10, 11, 14]

Patients with COP usually have a mild or moderate restrictive ventilatory defect. Airflow obstruction may be present in smokers. The transfer factor for carbon monoxide is reduced. Mild hypoxaemia at rest and/or on exercise is common. Hypoxaemia is occasionally severe but is not a characteristic feature of COP (in contrast with the usual airflow obstruction observed in patients with constrictive bronchiolitis especially after lung transplant or bone marrow graft).

Bronchoalveolar lavage and laboratory findings

Broncholveolar lavage helps especially to identify possible causes of organising pneumonia

and particularly infections (as *Pneumocystis carinii* pneumonia). The differential white cell count in COP may show a characteristic "mixed pattern" with increased lymphocytes (20–40%), neutrophils (about 10%), eosinophils and sometimes the presence of some plasma cells or mast cells [3, 8, 15].

The erythrocyte sedimentation rate and C-reactive protein level are increased, and there is a moderate leucocytosis at blood cell count, with an increased proportion of neutrophils.

Diagnosis of cryptogenic organising pneumonia

The diagnosis of COP requires both typical pathological and clinicoradiological features (allowing the diagnosis of organising pneumonia), and the lack of any recognised cause or significant associated disorder.

Lung biopsy specimens show intra-alveolar buds of granulation tissue consisting of fibroblasts, myofibroblasts, and loose connective tissue. Bronchiolar lesions (when present) consist of similar buds of granulation tissue inside the airway lumen [1, 16, 17]. Organising pneumonia is the most conspicuous pathological feature in COP, and not just a minor associated lesion as seen in other conditions like vasculitis (especially Wegener's granulomatosis), eosinophilic pneumonia, hypersensitivity pneumonitis, or nonspecific interstitial pneumonia. Careful examination is necessary to rule

out any possible cause of organising pneumonia (and especially infection using special stains).

Video-assisted thoracoscopic lung biopsy is now the best technique for obtaining the large lung specimens necessary to make the diagnosis of COP with confidence. Transbronchial lung biopsy may show organising pneumonia but does not allow the exclusion of associated disorders. Diagnosing organising pneumonia by transbronchial biopsy is acceptable in quite typical cases, but careful follow-up is necessary in order to prompt a surgical biopsy if the evolution under treatment is unusual.

The diagnosis of COP seems to be increasingly made without biopsy in clinical practice. This may be risky since other disorders like primary pulmonary lymphomas may mimic COP on imaging.

Differential diagnosis of cryptogenic organising pneumonia

Table 1 Infectious causes of organising pneumonia (adapted from reference [21]).

Bacteria	
Chlamydia pneumoniae	
Coxiella burnetii	
Legionella pneumophila	
Mycoplasma pneumoniae	
Nocardia asteroides	
Pseudomonas aeruginosa	
Serratia marcescens	
Staphylococcus aureus	
Streptococcus pneumoniae	
Viruses	
Herpes virus	
Human immunodeficiency virus	
Influenza virus	
Parainfluenza virus	
Parasites	
Plasmodium vivax	
Fungi	
Cryptococcus neoformans	
Penicillium janthinellum	
Pneumocystis carinii (in AIDS)	

Once the diagnosis is proven histopathologically, organising pneumonia is further called cryptogenic only in cases where no determined cause is found, and where no specific context is present in association with organising pneumonia.

Organising pneumonia of determined cause

Several types of infection may cause organising pneumonia (table 1), when the inflammatory process remains active with further organisation of the intra-alveolar fibrinous exudate, despite control of the infectious organism by antibiotics.

Drugs may also cause organising pneumonia (table 2). Resolution of organising pneumonia typically occurs after stopping the drug.

A syndrome quite similar to cryptogenic organising pneumonia may develop in women receiving radiation therapy to the breast for cancer [18–20]. In contrast with usual radiation pneumonitis, pulmonary infiltrates occur or migrate outside of the radiation field and regress with corticosteroids without sequelae.

Table 2 Drugs identified as cause of organising pneumonia (adapted from reference [21]).

5-aminosalicylic acid
Acebutolol
Acramin FWN
Amiodarone
Amphotericine
Bleomycin
Busulphan
Carbamazepine
Cocaine
Fluoxetine
Gold salts
Interferon alpha
Interferon beta-1a
L-tryptophan
Mesalazine
Minocycline
Nilutamide
Paraquat
Phenytoin
Sotalol
Sulfasalazine
Ticlopidine

Organising pneumonia of unknown cause occurring in a specific context [21]

Organising pneumonia may occur in association with inflammatory and/or systemic disorders, especially the connective tissue disorders as the idiopathic inflammatory myopathies syndrome. Organising pneumonia also occurs in rheumatoid arthritis and Sjögren's syndrome.

Disorders mimicking organising pneumonia

The main disorders resembling the typical imaging features of COP (patchy alveolar opacities with air bronchogram) consist mainly of the low grade pulmonary lymphomas and bronchioloalveolar carcinoma. These must be carefully excluded, especially primary pulmonary lymphomas which may initially markedly improve with corticosteroid treatment.

Treatment of organising pneumonia

Corticosteroids are the current standard treatment of COP [9, 11, 21], although spontaneous improvement and slow improvement after prolonged treatment with erythromycin have been reported. Clinical manifestations improve within 48 hours with corticosteroids. Radiographic pulmonary infiltrates usually disappear within a few weeks.

In patients with typical COP we start with a dose of about 0.75 mg/kg/day. After 2 to 4 weeks, the dose is gradually tapered. Relapses occur frequently as the dose of corticosteroids is reduced or after stopping treatment [22]. The final outcome is not significantly affected by the occurrence of relapses [22]. The duration of treatment is usually between 6 and 12 months, but some patients have successive relapses and require treatment for much longer.

The prognosis in typical COP is excellent in the vast majority of patients treated with corticosteroids [21–23].

Patients with severe and rapidly progressive

COP have been occasionally reported [24, 25]. Such cases may more likely represent acute interstitial pneumonia or organising acute respiratory distress syndrome (ARDS). Some patients with severe disease requiring assisted ventilation may improve completely with corticosteroids. Factors reported to be associated with a poor outcome in COP include a predominantly interstitial pattern on imaging, lack of lymphocytosis at BAL differential cell count, associated disorders [23], and a finding on histology of scarring and remodelling of the lung parenchyma in addition to organising pneumonia [26].

Cytotoxic drugs (cyclophosphamide, azathioprine), occasionally used to treat COP [24, 27, 28], have not been evaluated. Cyclophosphamide may be used only exceptionally in severely ill patients who do not improve with corticosteroid treatment within a few days and in patients who fail to improve despite a prolonged course of corticosteroids.

Conclusion

COP is now a rare but well-recognised entity, with characteristic clinical and radiological features and pathological diagnostic criteria.

Whether the cause of COP is unique or whether it is the common inflammatory denominator of several distinct triggers is not known.

Corticosteroid treatment is very effective, but the dose and length of treatment have not been clearly established. Some patients are probably overtreated whereas others would benefit from longer treatment. Correspondence:
Professor J. F. Cordier
Service de Pneumologie
Hôpital Louis Pradel
BP Lyon Montchat
F-69394 Lyon Cedex, France
E-Mail: germop@univ-lyon1.fr

References

- 1 Colby TV. Pathologic aspects of bronchiolitis obliterans organizing pneumonia. Chest 1992;102:38S-43S.
- 2 Bartter T, Irwin RS, Nash G, Balikian JP, Hollingsworth HH. Idiopathic bronchiolitis obliterans organizing pneumonia with peripheral infiltrates on chest roentgenogram. Arch Intern Med 1989;149:273–9.
- 3 Cordier JF, Loire R, Brune J. Idiopathic bronchiolitis obliterans organizing pneumonia. Definition of characteristic clinical profiles in a series of 16 patients. Chest 1989;96:999–1004.
- 4 Davison AG, Heard BE, McAllister WAC, Turner-Warwick ME. Cryptogenic organizing pneumonitis. Q J Med 1983;52: 382–94.
- 5 Epler GR, Colby TV, McLoud TC, Carrington CB, Gaensler EA. Bronchiolitis obliterans organizing pneumonia. N Engl J Med 1985;312:152–8.
- 6 Lohr RH, Boland BJ, Douglas WW, Dockrell DH, Colby TV, Swensen SJ et al. Organizing pneumonia. Features and prognosis of cryptogenic, secondary, and focal variants. Arch Intern Med 1997;157:1323–9.
- 7 Yamamoto M, Ina Y, Kitaichi M, Harasawa M, Tamura M. Clinical features of BOOP in Japan. Chest 1992;102:21S-5S.
- 8 Izumi T, Kitaichi M, Nishimura K, Nagai S. Bronchiolitis obliterans organizing pneumonia. Clinical features and differential diagnosis. Chest 1992;102:715–9.
- 9 King TE, Jr., Mortenson RL. Cryptogenic organizing pneumonitis. The North American Experience. Chest 1992;102:85-138
- 10 Miyagawa Y, Nagata N, Shigematsu N. Clinicopathological study of migratory lung infiltrates. Thorax 1991;46:233–8.
- 11 Costabel U, Teschler H, Schoenfeld B, Hartung W, Nusch A, Guzman J et al. BOOP in Europe. Chest 1992;102:14S-20S.
- 12 Epstein DM, Bennett MR. Bronchiolitis obliterans organizing pneumonia with migratory pulmonary infiltrates. AJR 1992;158:515-7.
- 13 Muller NL, Staples CA, Miller RR. Bronchiolitis obliterans organizing pneumonia: CT features in 14 patients. AJR 1990; 154:983–7.
- 14 Guerry-Force ML, Muller NL, Wright JL, Wiggs B, Coppin C, Pare PD, et al. A comparison of bronchiolitis obliterans with organizing pneumonia, usual interstitial pneumonia, and small airways disease. Am Rev Respir Dis 1987;135:705–12.
- 15 Costabel U, Teschler H, Guzman J. Bronchiolitis obliterans organizing pneumonia (BOOP): the cytological and immunocytological profile of bronchoalveolar lavage. Eur Respir J 1992;5:791–7.

- 16 Katzenstein AL, Myers JL, Prophet WD, Corley LS, 3rd, Shin MS. Bronchiolitis obliterans and usual interstitial pneumonia. A comparative clinicopathologic study. Am J Surg Pathol 1986:10:373–81.
- 17 Colby TV, Myers JL. Clinical and histologic spectrum of bronchiolitis obliterans including bronchiolitis obliterans organizing pneumonia. Semin Respir Med 1992;13:119–33.
- 18 Crestani B, Valeyre D, Roden S, Wallaert B, Dalphin JC, Cordier JF, et al. Bronchiolitis obliterans organizing pneumonia syndrome primed by radiation therapy to the breast. Am J Respir Crit Care Med 1998;158:1929–35.
- 19 Arbetter KR, Prakash UBS, Tazelaar HD, Douglas WW. Radiation-induced pneumonitis in the "nonirradiated" lung. Mayo Clin Proc 1999;74:27–36.
- 20 Flowers JR, Clunie G, Burke M, Constant O. Bronchiolitis obliterans organizing pneumonia: the clinical and radiological features of seven cases and a review of the literature. Clin Radiol 1992;45:371–7.
- 21 Cordier JF. Organising pneumonia. Thorax 2000;55:318-28.
- 22 Lazor R, Vandevenne A, Pelletier A, Leclerc P, Court-Fortune I, Cordier JF, et al. Cryptogenic organizing pneumonia: characteristics of relapses in a series of 48 patients. Am J Respir Crit Care Med 1999;159:A65
- 23 Costabel U, Guzman J, Teschler H. Bronchiolitis obliterans with organising pneumonia: outcome. Thorax 1994;50 (suppl 1):S59–64.
- 24 Cohen AJ, King TE, Jr., Downey GP. Rapidly progressive bronchiolitis obliterans with organizing pneumonia. Am J Respir Crit Care Med 1994;149:1670–5.
- 25 Nizami IY, Kissner DG, Visscher DW, Dubaybo BA. Idiopathic bronchiolitis obliterans with organizing pneumonia. An acute and life-threatening syndrome. Chest 1995;108:271–7.
- 26 Yousem SA, Lohr RH, Colby TV. Idiopathic bronchiolitis obliterans organizing pneumonia/cryptogenic organizing pneumonia with unfavorable outcome: pathologic predictors. Mod Pathol 1997;10:864–71.
- 27 Wright L, King TE. Cryptogenic organizing pneumonia (idiopathic bronchiolitis obliterans organizing pneumonia): an update. Clin Pulm Med 1997;4:152–8.
- 28 Purcell IF, Bourke SJ, Marshall SM. Cyclophosphamide in severe steroid-resistant bronchiolitis obliterans organizing pneumonia. Respir Med 1997;91:175–7.



The many reasons why you should choose SMW to publish your research

What Swiss Medical Weekly has to offer:

- SMW's impact factor has been steadily rising, to the current 1.537
- Open access to the publication via the Internet, therefore wide audience and impact
- Rapid listing in Medline
- LinkOut-button from PubMed with link to the full text website http://www.smw.ch (direct link from each SMW record in PubMed)
- No-nonsense submission you submit a single copy of your manuscript by e-mail attachment
- Peer review based on a broad spectrum of international academic referees
- Assistance of our professional statistician for every article with statistical analyses
- Fast peer review, by e-mail exchange with the referees
- Prompt decisions based on weekly conferences of the Editorial Board
- Prompt notification on the status of your manuscript by e-mail
- Professional English copy editing
- No page charges and attractive colour offprints at no extra cost

Editorial Board

Prof. Jean-Michel Dayer, Geneva

Prof. Peter Gehr, Berne

Prof. André P. Perruchoud, Basel

Prof. Andreas Schaffner, Zurich

(Editor in chief)

Prof. Werner Straub, Berne

Prof. Ludwig von Segesser, Lausanne

International Advisory Committee

Prof. K. E. Juhani Airaksinen, Turku, Finland Prof. Anthony Bayes de Luna, Barcelona, Spain

Prof. Hubert E. Blum, Freiburg, Germany

Prof. Walter E. Haefeli, Heidelberg, Germany

Prof. Nino Kuenzli, Los Angeles, USA

Prof. René Lutter, Amsterdam,

The Netherlands

Prof. Claude Martin, Marseille, France

Prof. Josef Patsch, Innsbruck, Austria

Prof. Luigi Tavazzi, Pavia, Italy

We evaluate manuscripts of broad clinical interest from all specialities, including experimental medicine and clinical investigation.

We look forward to receiving your paper!

Guidelines for authors: http://www.smw.ch/set_authors.html

Impact factor Swiss Medical Weekly

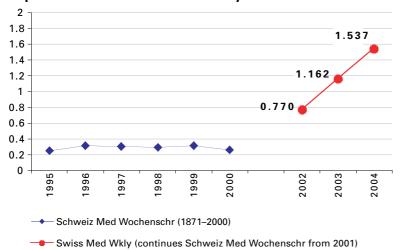

EMH SCHWABE

All manuscripts should be sent in electronic form, to:

EMH Swiss Medical Publishers Ltd. SMW Editorial Secretariat Farnsburgerstrasse 8 CH-4132 Muttenz

Manuscripts: Letters to the editor: Editorial Board: Internet: submission@smw.ch letters@smw.ch red@smw.ch http://www.smw.ch