## Intracellular bacteria in Hodgkin's disease and sclerosing mediastinal B-cell lymphoma: sign of a bacterial aetiology?

Christian Sauter<sup>a</sup>, Michael O. Kurrer<sup>b</sup>

<sup>a</sup> Division of Oncology, Department of Medicine, University Hospital, Zurich, Switzerland

<sup>b</sup> Department of Pathology, University Hospital, Zurich, Switzerland

## Summary

*Background:* The aetiology of Hodgkin's disease is still unknown more than 160 years after its original description. In recent years a viral aetiology was the preferred hypothesis. Epidemiological, clinical, laboratory, and histological findings, however, point rather to a bacterial aetiology.

*Methods:* In the histological work-up of tissues from patients suffering from malignant lymphoma periodic acid-Schiff (PAS) stains are routinely done. In several bacterial infections intracellular PAS-positive material can be observed. We examined PAS-stained slides at magnifications of 1000× of six Hodgkin and twelve Non-Hodgkin patients.

Results: We found PAS-positive diastase resist-

ant intracellular rods and spheres in all Hodgkin patients and in all of the six patients suffering from sclerosing mediastinal B-cell lymphomas, but not in the other Non-Hodgkin lymphomas.

*Conclusions:* The diastase resistant PAS-positive structures are compatible with intracellular bacteria. After gastric MALT-lymphoma and gastric non-cardia adenocarcinoma it appears that Hodgkin's disease and sclerosing mediastinal Bcell lymphomas may also be human tumors related to bacteria.

Key words: Hodgkin's disease; sclerosing mediastinal B-cell lymphoma; aetiology; bacteria

## Introduction

During the last few years the discussion about the bacterial aetiologies of malignant tumors was revived. In Xenopus a mycobacterium was shown to be related to a lymphosarcoma [1]. In mice a He*licobacter* species was found to be a likely candidate for the aetiology of hepatocellular tumors [2]. A connection of bacteria to human neoplasms was shown for gastric MALT-lymphoma [3–5] and for gastric non-cardia adenocarcinoma, where Helicobacter pylori has been accepted as a definite biological carcinogen by the WHO / IARC [6]. Some benign human tumors are also related to bacteria such as cutaneous bacillary angiomatosis (Bartonella, formerly Rochalimaea quintana) [7], or benign lymphomas (Bartonella henselae) [8]. Agrobacterium tumefaciens is known to induce malignant tumors in plants [9]. The relationship now being established between bacteria and certain plant, animal, and human malignant tumors gives rise to the following question: are there more tumors where bacteria might play an aetiological role? We propose that the pathogenesis of Hodgkin's disease is

similar to the one of crown gall tumors in plants [10], where a natural exchange of genetic material from *Agrobacterium tumefaciens* (oncogenic plasmids) to plant cells induces malignant tumors in dicotyledones [11]. The "crown gall" hypothesis for Hodgkin's disease would explain the clinical observations of a bacterial infection *and* the behaviour as a malignant tumor. In addition regression of Hodgkin's disease by antibiotics has been described [12].

Periodic acid-Schiff (PAS) staining is known to be an important clue to the histological identification of intracellular bacteria such as *Tropheryma whipplei* [13]. In the histological work-up of tissue of malignant lymphomas periodic acid-Schiff (PAS) stains are routinely done, but not examined at magnifications above  $400 \times$  where bacteria could be detected. We screened the PAS-stained slides at a magnification of  $1000 \times$  of twelve patients suffering from Non-Hodgkin's lymphoma and six patients suffering from Hodgkin's disease.

## **Methods**

PAS-stained slides of six Hodgkin and twelve Non-Hodgkin patients were screened for PAS-positive intracellular structures at a magnification of 1000× (oil immersion); at least 2400 cells in each slide were examined.

## **Results**

PAS-positive diastase-resistant intracellular rods and spheres could be observed in Hodgkin's disease and sclerosing mediastinal B-cell lymphomas, but not in other non-Hodgkin lymphomas (table 1). Figure 1 shows the rods and the spheres. The rods are about 3  $\mu$ m in length and  $0.5 \ \mu m$  in width.

#### Table 1

Microscopic examination of PAS-stained slides at a magnification of  $\times$  1000; number of cells containing rods and spheres per about 2400 cells examined per slide.

Patient	diagnosis	rods	spheres
1-6	Non-Hodgkin lymphoma, large cell	0	0
7	Hodgkin's disease, nodular sclerosis	3	23
8	Hodgkin's disease, nodular sclerosis	13	33
9	Hodgkin's disease, nodular sclerosis	10	7
10	Hodgkin's disease, nodular sclerosis	4	8
11	Hodgkin's disease, nodular sclerosis	6	12
12	Hodgkin's disease, nodular sclerosis	14	33
13	Sclerosing mediastinal B-cell lymphoma	18	4
14	Sclerosing mediastinal B-cell lymphoma	6	4
15	Sclerosing mediastinal B-cell lymphoma	6	11
16	Sclerosing mediastinal B-cell lymphoma	9	8
17	Sclerosing mediastinal B-cell lymphoma	3	1
18	Sclerosing mediastinal B-cell lymphoma	5	7

#### Figure 1

Periodic acid-Schiff (PAS) stained sections of lymph nodes: (A), (B), (C): Hodgkin's disease (× 2000). (D): Sclerosing mediastinal B-cell lymphoma (× 1000). A: Intracellular rods (arrow).

- B: Intracellular spheres and rod (arrow).
- C: Adjacent cells with rods (arrow) and sphere.
- D: Intracellular rods (arrow).

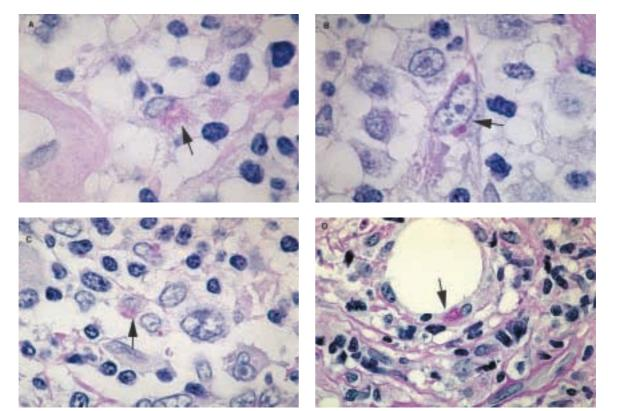

## Discussion

In 1995 one of the authors put forward the hypothesis that Hodgkin's disease is a human counterpart of bacterially induced crown-gall tumors in plants [10], where *Agrobacterium tumefaciens* is the aetiologic agent [9]. In Hodgkin's disease many features suggest a bacterial infection. Ever since the first description of Hodgkin's disease the search for aetiological agents including bacteria and fungi was intensive but unsuccessful. A viral aetiology was thought more probable when Epstein-Barr virus DNA was detected in Hodgkin's disease tissue [14]. Epidemiological, clinical, laboratory, histological and treatment features, however, point rather to a bacterial aetiology:

*Epidemiology:* Two main epidemiological patterns are found in Hodgkin's disease: 1. In developing countries a first peak is found in childhood, a low incidence in the third decade, and a second peak in older adults [15]. 2. In industrialized countries a low incidence is observed in children, a first peak in young adults and a second one in older adults. These epidemiological patterns may suggest a bacterial disease such as tuberculosis. Epidemiological studies by Vianna et al. [16] suggest an incubation period of years like for lepra.

*Presentation:* In over 90% of Hodgkin patients the disease manifests itself in lymph nodes draining the respiratory tract [17]. With this pattern of presentation an airborne infection is quite probable.

*Symptoms and laboratory findings*: The fluctuating fever, chills, and night-sweats as observed in Hodgkin patients are most typical of a chronic bacterial infection. The laboratory findings (neutrophilia, increased blood sedimentation rate and elevated C-reactive protein concentrations) point in the same direction.

*Histology:* In contrast to "true" neoplasms there is no coherent tumor cell population. A mixture of lymphocytes, macrophages, eosinophils, plasma cells, fibroblasts, and others is found in the tissue affected by Hodgkin's disease. Hodgkin / Reed-Sternberg cells which are believed to be the malignant cell population represent only about 0.1% to 1% [18]. The histological picture is rather compatible with a granuloma as seen in chronic bacterial infections than with "true" neoplasms.

Treatment: Hodgkin's disease is successfully treated by radiotherapy and chemotherapy. Is this success compatible with a bacterial aetiology? We think it is at least in early Hodgkin's disease. Prior to the use of antibiotics localised infections were successfully treated by radiotherapy [19]. Cytotoxic drugs used in the treatment of Hodgkin's disease show antibacterial activity [20]. The Creactive protein (CRP) is typically elevated in bacterial infections and Hodgkin's disease. After the implementation of a successful antibiotic treatment of a bacterial infection the CRP serum-level decreases by about 50% within 24 hours [21]. The CRP serum-concentration during the first days of a successful chemotherapy of Hodgkin's disease shows a similar kinetic [22].

The dimensions of the intracellular rods we observed (about 3 µm in length and 0.5 µm in width) and the diastase-resistant PAS-positivity are compatible with several groups of bacteria such as the  $\alpha$ -2 subgroup of proteobacteria: *Bartonella* is related to benign human tumors including lymphomas. Agrobacterium tumefaciens belonging to the same subgroup of proteobacteria is known to induce malignant tumors in plants [9]. The PASpositive spheres we interpreted as accumulation of bacterial residues in phagosomes as in Tropheryma whipplei infections. As in other bacteria-induced tumors (e.g. crown-gall disease, gastric MALT lymphomas) the rods are not found in the tumor cells but in macrophages like in Tropheryma whipplei infections. The rods observed here cannot be ceroid pigments because of their morphology and staining properties. PCR and electronmicroscopic investigations are under way.

In conclusion we propose that bacteria play an aetiological role in Hodgkin's disease and sclerosing mediastinal B-cell lymphoma which is a well defined disease entity [23].

We thank Regula Rüegg for photographic assistance and Elisabeth Sauter for linguistic help.

Correspondence: Professor Christian Sauter, M.D. Ringstrasse 60 CH-8057 Zurich E-Mail: cesauter@bluewin.ch

## References

- Asfari M. Mycobacterium-induced infectious granuloma in Xenopus: histopathology and transmissibility. Cancer Res 1988; 48:958–63.
- 2 Ward JM, Fox JG, Anver MR, Haines DC, George CV, Collins MJ Jr, et al. Chronic active hepatitis and associated liver tumors in mice caused by a persistent bacterial infection with a novel *Helicobacter* species. J Natl Cancer Inst 1994;86:1222–7.
- 3 Husell T, Isaacson PG, Crabtree JE, Spencer J. Cells from lowgrade B-cell gastric lymphoma of mucosa-associated lymphoid tissue proliferate in response to *Helicobacter pylori*. Lancet 1993;342:571–74.
- 4 Wotherspoon AC, Doglioni C, Diss TC, Pan L, Moschini A, de Boni M, et al. Regression of primary low-grade B-cell lymphoma of mucosa-associated lymphoid tissue after eradication of *Helicobacter pylori*. Lancet 1993;342:575–7.
- 5 Stolte M, Eidt S. Healing gastric maltoma by eradication of *H. pylori*? Lancet 1993;342:568.
- 6 Logan RPH. Helicobacter pylori and gastric cancer. Lancet 1994;344:1078–79.
- 7 Koehler JE, Quinn FD, Berger TG, Le Boit PE, Tappero JW. Isolation of *Rochalimaea* species from cutaneous and osseous lesions of bacillary angiomatosis. N Engl J Med 1992;327: 1625–31.
- 8 Dolan MJ, Wong MT, Regnery RL, Jorgensen JH, Garcia M, Peters J, et al. Syndrome of *Rochalimaea henselae* adenitis suggesting cat scratch disease. Ann Intern Med 1993;118:331–6.
- 9 Caplan A, Herrera-Estrella L, Inzé D, et al. Introduction of genetic material into plant cells. Science 1983;222:815–21.
- 10 Sauter C. Is Hodgkin's disease a human counterpart of bacterially induced crown-gall tumours? Lancet 1995;346:1433.
- 11 Yusibov VM, Steck TR, Gupta V, Gelvin SB. Association of single-stranded transferred DNA from *Agrobacterium tumefaciens* with tobacco cells. Proc Natl Acad Sci USA 1994;91:2994–8.

- 12 Sauter Chr, Blum S. Regression of lung lesions in Hodgkin's disease by antibiotics: case report and hypothesis on the etiology of Hodgkin's disease. Am J Clin Oncol 2002; in press.
- 13 Walter R, Bachmann SP, Schaffner A, Rüegg R, Schoedon G. Bone marrow involvement in Whipple's disease: rarely reported, but really rare? Brit J Haemat 2001;112:677–9.
- 14 Weiss LM, Strickler JG, Warnke RA, et al. Epstein-Barr viral DNA in tissues of Hodgkin's disease. Am J Pathol 1987;129: 86–91.
- 15 Correa P, O'Connor GT. Epidemiologic patterns of Hodgkin's disease. Int J Cancer 1971;8:192–201.
- 16 Vianna NJ, Polan AK. Epidemiologic evidence for transmission of Hodgkin's disease. New Engl J Med 1973;289:499–502.
- 17 DeVita VT, Hellman S, Jaffe ES. Hodgkin's disease. In: DeVita VT, Hellman S, Rosenberg SA, editors. Cancer; principles and practices of oncology, 4th ed. Philadelphia: J. B. Lippincott, 1993. p. 1828.
- 18 Kaplan HS. Hodgkin's disease. 2nd ed. Cambridge: Harvard University Press; 1980. p. 52–115.
- 19 Hassenstein E. Strahlenbehandlung entzündlicher Erkrankungen – heute noch indiziert. Med Klin 1976;71:1117–9.
- 20 Bronzetti G, Zeiger E, Malling HV. Genetic toxicity of procarbazine in bacteria and yeast. Mutat Res 1979;68:51–8.
- 21 Baltz M, Rowe IF, Pepys MB. In vivo turnover studies of Creactive protein. Clin Exp Immunol 1985;59:243–50.
- 22 Lippuner T, Sauter Chr. Course of C-reactive protein (CRP) in the first days of chemotherapy for Hodgkin's disease: possible clue to the etiology. Proc Amer Soc Clin Oncol 1993;12:367.
- 23 Norton AJ, Isaacson PG. Detailed phenotypic analysis of B-cell lymphoma using a panel of antibodies reactive in routinely fixed wax-embedded tissue. Am J Pathol 1987;128:225–40.

## Swiss Medical Weekly

Official journal of the Swiss Society of Infectious disease the Swiss Society of Internal Medicine the Swiss Respiratory Society

# The many reasons why you should choose SMW to publish your research

What Swiss Medical Weekly has to offer:

- SMW's impact factor has been steadily rising, to the current 1.537
- Open access to the publication via the Internet, therefore wide audience and impact
- Rapid listing in Medline
- LinkOut-button from PubMed with link to the full text website http://www.smw.ch (direct link from each SMW record in PubMed)
- No-nonsense submission you submit a single copy of your manuscript by e-mail attachment
- Peer review based on a broad spectrum of international academic referees
- Assistance of our professional statistician for every article with statistical analyses
- Fast peer review, by e-mail exchange with the referees
- Prompt decisions based on weekly conferences of the Editorial Board
- Prompt notification on the status of your manuscript by e-mail
- Professional English copy editing
- No page charges and attractive colour offprints at no extra cost

## Impact factor Swiss Medical Weekly



Editorial Board Prof. Jean-Michel Dayer, Geneva Prof. Peter Gehr, Berne Prof. André P. Perruchoud, Basel Prof. Andreas Schaffner, Zurich (Editor in chief) Prof. Werner Straub, Berne Prof. Ludwig von Segesser, Lausanne

International Advisory Committee Prof. K. E. Juhani Airaksinen, Turku, Finland Prof. Anthony Bayes de Luna, Barcelona, Spain Prof. Hubert E. Blum, Freiburg, Germany Prof. Walter E. Haefeli, Heidelberg, Germany Prof. Nino Kuenzli, Los Angeles, USA Prof. René Lutter, Amsterdam, The Netherlands Prof. Claude Martin, Marseille, France Prof. Josef Patsch, Innsbruck, Austria Prof. Luigi Tavazzi, Pavia, Italy

We evaluate manuscripts of broad clinical interest from all specialities, including experimental medicine and clinical investigation.

We look forward to receiving your paper!

Guidelines for authors: http://www.smw.ch/set\_authors.html



All manuscripts should be sent in electronic form, to:

EMH Swiss Medical Publishers Ltd. SMW Editorial Secretariat Farnsburgerstrasse 8 CH-4132 Muttenz

Manuscripts:	submission@smw.ch
Letters to the editor:	letters@smw.ch
Editorial Board:	red@smw.ch
Internet:	http://www.smw.ch
Internet:	http://www.smw.ch