Peer reviewed article

# Pulmonary Langerhans' cell histiocytosis (histiocytosis X) following metastasising malignant melanoma

Theodor Tirilomis, Dieter Zenker, Masoud Mirzaie, Harald Dalichau Klinik für Thorax-, Herz- und Gefässchirurgie, Universität Göttingen, Germany

# **Summary**

Background: Pulmonary Langerhans' cell histiocytosis (histiocytosis X) is an uncommon, diffuse interstitial lung disease of unknown cause, mostly presenting in young smokers. Association of pulmonary Langerhans' cell histiocytosis with a malignant neoplasm is rare.

Case description and results: We present and discuss the case of a 48-year-old man (ex-smoker) with metastasising malignant melanoma. A few months after chemotherapy and a modified Whipple procedure for retroduodenal metastasis of a malignant melanoma, computer tomographic scans revealed intrapulmonary "ring-shaped structures". Endobronchial biopsies and bronchioal-veolar lavage showed no evidence of neoplasm or

inflammation. Open-lung biopsy was performed and revealed pulmonary Langerhans' cell histiocytosis.

Conclusion: To our knowledge this is the first reported case of pulmonary Langerhans' cell histiocytosis in association with malignant melanoma. Chemotherapy for malignant melanoma may be related to the development of pulmonary Langerhans' cell histiocytosis.

Key words: Langerhans' cell histiocytosis; Langerhans' cell granulomatosis; histiocytosis X; open-lung biopsy; retroduodenal metastasis; chemotherapy

## Introduction

Pulmonary Langerhans' cell histiocytosis, also known as histiocytosis X or Langerhans' cell granulomatosis, is an uncommon, diffuse interstitial lung disease primarily presenting in young adults. The disease is characterised by bronchiolocentric inflammation with secondary vascular changes. An association with malignancies is unusual, though

occasionally documented [1]. We report a case of pulmonary Langerhans' cell histiocytosis associated with malignant melanoma, which we believe to be the first such case reported.

# Case report

The patient was a 48 year old man with a medical history of metastasising malignant melanoma. The patient was an ex-smoker, reporting occasional cigarette smoking prior to the diagnosis of malignant melanoma.

Eight years previously a malignant melanoma of lentigo maligna melanoma type (1.2 mm thickness, Clark's level IV) was removed from the left proximal neck. He remained well for two years before lymphogenic metastasis occurred and left neck dissection had to be performed. Two years later local recurrence of the malignant melanoma developed and surgical resection was performed. A further two and half years later repeat local recurrence necessitated surgical resection. He remained well for one further year before lymphatic metastasis

reoccurred and repeat left neck dissection had to be performed. Three months later a metastatic lymphatic node of the left neck was resected and six months later left axillary dissection had to be performed for lymphatic metastasis. Four months after axillary dissection he developed abdominal symptoms with pain, vomiting, nausea and loss of appetite. Further diagnostic evaluation showed a large retroduodenal tumour and chemotherapy was started (tamoxifen, dacarbazine, cisplatin and carmustine). At the end of the first chemotherapy cycle the abdominal symptoms increased. Endoscopy showed significant duodenal stenosis and a modified Whipple procedure was performed. Histological examination of the tumour revealed metastasis of the known malignant melanoma.

No financial support declared.

Figure 1

A, B: Computed tomography scans of
the lungs showing
bilateral intrapulmonary "ring-shaped
structures".

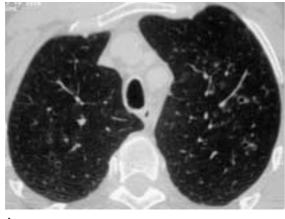

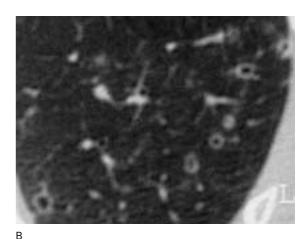

Three months after intestinal surgery the abdominal computed tomographic scans (CT) were without evidence of local or lymphatic recurrences, but the thoracic CT scans showed "ring-shaped structures" in both lungs. One month later repeat CT scan of the thorax was performed and there was distinct increase of these pulmonary "ring-shaped structures" (figure 1). The chest X-ray remained inconspicuous. Physical examination, laboratory studies, electrocardiogram, echocardiogram and pulmonary function were normal. Magnetic resonance imaging of the brain and bone scintigraphy with 99mTc-MDP excluded cerebral and osseous metastasis respectively.

Bronchoscopy showed a normal bronchial system and the histology of endobronchial biopsies and bronchioalveolar lavage was without evidence of tumour or inflammatory cells.

A left lateral thoracotomy was performed and multi-loculated nodules (maximum diameter 0.4 cm) were seen involving the whole lung. A wedge resection of the apical part of the left lower lobe containing multiple nodules was performed. These intrapulmonary nodules were moderately firm. Histological examination of the lesions showed scattered nodules, frequently next to small airways. The cellular infiltrates included lymphocytes, macrophages and histiocytic cells. In some of the nodules small cavities engulfed by macrophage infiltrates were present. In all specimens there was no evidence of bacterial or mycotic infection. The cellular infiltrates showed a positive reaction with anti-CD1a. The final diagnosis was pulmonary Langerhans' cell histiocytosis (histiocytosis X). There was no evidence of metastatic malignant melanoma.

### **Discussion**

In the case presented here, multifocal pulmonary metastasis of a malignant melanoma or a local retroduodenal recurrence via direct invasion of the inferior cava vein were the initially considered diagnoses, but further investigations, including CT scans of the abdomen, showed no evidence of local recurrence. Open-lung biopsy revealed the definitive and unexpected diagnosis of pulmonary Langerhans' cell histiocytosis (histiocytosis X).

Langerhans' cell histiocytosis is an uncommon granulomatous disease of unknown aetiology with several different manifestations: Abt-Letterer-Siwe disease (an aggressive systemic form), Hand-Schüller-Christian syndrome (triad of exophthalmos, diabetes insipidus, and bone lesions), and eosinophilic granuloma (single-organ involvement). Although pulmonary histiocytosis X is not an unusual presentation of the disease, primary involvement of the lungs is unusual, the pulmonary involvement usually being part of a multisystem process [2, 3].

The major trigger of histiocytosis X of the lungs in most patients is cigarette smoking [2, 4]. Langerhans' cells are differentiated cells of monocyte-macrophage lineage that function as antigenpresenting cells. Cigarette smoking causes an in-

crease in Langerhans' cells in the lungs of smokers [4, 5]. Cigarette smoke probably induces recruitment and activation of Langerhans' cells to the lung: through a) direct activation of Langerhans' cells by secreted cytokines, or b) activation of alveolar macrophages by release of bombesinlike peptides from airway neuroendocrine cells, or c) stimulation of the alveolar macrophages by other antigens in cigarette smoke [4]. Recurrence of the disease after lung transplantation supports the view that the primary abnormality lies in the Langerhans' cells or precursor dendritic cells [6]. In animal studies mice exposed to tobacco smoke develop an interstitial granulomatous inflammation similar to pulmonary Langerhans' cell histiocytosis in humans [7]. When tobacco smoking ceases the interstitial granulomatous inflammation return to control levels [7]. Clinical reports also document stabilisation of clinical symptoms and objective radiographic improvement and improvement in lung function after cessation of smoking [8, 9]. Smoking cessation is an essential part of the treatment. In our case the patient had occasionally smoked in the past, but after the diagnosis of malignant melanoma eight years previously, he had stopped cigarette smoking completely. As mentioned above when cigarette smoking ceases the major trigger of pulmonary Langerhans' cell histiocytosis is eliminated.

Association of Langerhans' cell histiocytosis with a malignant neoplasm is rare, the most common of which are Hodgkin's disease, non-Hodgkin's lymphoma and acute non-lymphoblastic lymphoma as well as solid tumours, mostly lung carcinoma, breast carcinoma, thyroid carcinoma and central nervous system tumours. In most cases Langerhans' cell histiocytosis predates or occurs concurrently with the associated neoplasm. Only a small number of cases of malignant neoplasms preceding Langerhans' cell histiocytosis have been reported [1]. In patients with a malignant melanoma development of Langerhans' cell histiocytosis in lymph nodes but not in the lungs has been reported [10, 11]. Regarding the pathogenic mechanism of Langerhans' cell histiocytosis in association with malignant neoplasms, two hypotheses have been suggested: the development of Langerhan' cell histiocytosis a) as a reactive response to the malignant neoplasm or b) as a result of the chemotherapy [1,

10, 12]. In the case presented if the development of Langerhans' cell histiocytosis were a reactive response to the malignant melanoma, lymph nodes within the drainage site of the cutaneous malignant melanoma and not in the lungs would be the expected site. In this case pulmonary Langerhans' cell histiocytosis developed after chemotherapy for metastasis of the malignant melanoma. Development of pulmonary Langerhans' cell histiocytosis after chemotherapy has been reported in patients with Hodgkin's disease [12].

Although the exact mechanism is not known, in our case, chemotherapy for metastasising malignant melanoma resulted in the development of pulmonary Langerhans' cell histiocytosis.

Correspondence: Theodor Tirilomis, MD Universität Göttingen Klinik für Thorax-, Herz- und Gefässchirurgie Robert-Koch-Strasse 40 D-37075 Göttingen E-Mail: theodor.tirilomis@med.uni-goettingen.de

# References

- Egeler RM, Neglia JP, Puccetti DM, Brennan CA, Nesbit ME. Association of Langerhans cell histiocytosis with malignant neoplasms. Cancer 1993;71:865–73.
- 2 Colby TV, Lombard C. Histiocytosis X in the lung. Hum Pathol 1983;14:847–56.
- 3 Basset F, Corrin B, Spencer H, Lacronique J, Roth C, Soler P, et al. Pulmonary histiocytosis X. Am Rev Respir Dis 1978;118:
- 4 Vassallo R, Ryu JH, Colby TV, Hartman T, Limper AH. Pul-monary Langerhans'-cell histiocytosis. N Engl J Med 2000;342: 1969–78.
- 5 Casolaro MA, Bernaudin JF, Saltini C, Ferrans VJ, Crystal RG. Accumulation of Langerhans' cells on the epithelial surface of the lower respiratory tract in normal subjects in association with cigarette smoking. Am Rev Respir Dis 1988;137:406–11.
- 6 Gabbay E, Dark JH, Ashcroft T, Milne D, Gibson GJ, Healy M, Corris PA. Recurrence of Langerhans' cell granulomatosis following lung transplantation. Thorax 1998;53:326–7.

- 7 Zeid NA, Muller HK. Tobacco smoke induced lung granulomas and tumours: association with pulmonary Langerhans cells. Pathology 1995;27:247–54.
- 8 Von Essen S, West W, Sitorius M, Rennard SI. Complete resolution of roentgenographic changes in a patient with pulmonary histocytosis X. Chest 1990;98:765–7.
- 9 Mogulkoc N, Veral A, Bishop PW, Bayindir U, Pickering CA, Egan JJ. Pulmonary Langerhans' cell histiocytosis: radiological resolution following smoking cessation. Chest 1999;115:1452– 5.
- 10 Richmond I, Eyden BP, Banerjee SS. Intranodal Langerhans' cell histiocytosis associated with malignant melanoma. Histopathology 1995;26:380–2.
- 11 Roufosse C, Lespagnard L, Salés F, Bron D, Dargent J-L. Langerhans' cell histiocytosis associated with simultaneous lymphocyte predominance Hodgkin's disease and malignant melanoma. Hum Pathol 1998;29:200–1.
- 12 Shanley DJ, Lerud KS, Luetkehans TJ. Development of pulmonary histiocytosis X after chemotherapy for Hodgkin disease. Am J Rad 1990;155:741–2.



# The many reasons why you should choose SMW to publish your research

What Swiss Medical Weekly has to offer:

- SMW's impact factor has been steadily rising, to the current 1.537
- Open access to the publication via the Internet, therefore wide audience and impact
- Rapid listing in Medline
- LinkOut-button from PubMed with link to the full text website http://www.smw.ch (direct link from each SMW record in PubMed)
- No-nonsense submission you submit a single copy of your manuscript by e-mail attachment
- Peer review based on a broad spectrum of international academic referees
- Assistance of our professional statistician for every article with statistical analyses
- Fast peer review, by e-mail exchange with the referees
- Prompt decisions based on weekly conferences of the Editorial Board
- Prompt notification on the status of your manuscript by e-mail
- Professional English copy editing
- No page charges and attractive colour offprints at no extra cost

### Editorial Board

Prof. Jean-Michel Dayer, Geneva

Prof. Peter Gehr, Berne

Prof. André P. Perruchoud, Basel

Prof. Andreas Schaffner, Zurich

(Editor in chief)

Prof. Werner Straub, Berne

Prof. Ludwig von Segesser, Lausanne

### International Advisory Committee

Prof. K. E. Juhani Airaksinen, Turku, Finland Prof. Anthony Bayes de Luna, Barcelona, Spain

Prof. Hubert E. Blum, Freiburg, Germany Prof. Walter E. Haefeli, Heidelberg, Germany

Prof. Nino Kuenzli, Los Angeles, USA

Prof. René Lutter, Amsterdam,

The Netherlands

Prof. Claude Martin, Marseille, France

Prof. Josef Patsch, Innsbruck, Austria

Prof. Luigi Tavazzi, Pavia, Italy

We evaluate manuscripts of broad clinical interest from all specialities, including experimental medicine and clinical investigation.

We look forward to receiving your paper!

Guidelines for authors: http://www.smw.ch/set\_authors.html

### Impact factor Swiss Medical Weekly

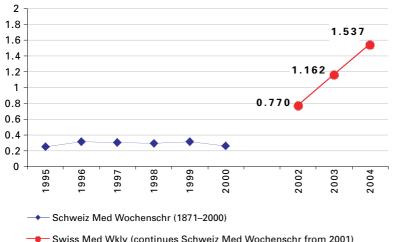

Swiss Med Wkly (continues Schweiz Med Wochenschr from 2001)



All manuscripts should be sent in electronic form, to:

EMH Swiss Medical Publishers Ltd. SMW Editorial Secretariat Farnsburgerstrasse 8 CH-4132 Muttenz

Manuscripts: Letters to the editor: Editorial Board: Internet:

submission@smw.ch letters@smw.ch red@smw.ch http://www.smw.ch